

Arthropods in dermatology

Christopher J. Steen, MD, Paul A. Carbonaro, MD, and
Robert A. Schwartz, MD, MPH
Newark, New Jersey

Arthropods are important in medicine for a multitude of reasons. Their bites and stings may induce allergic reactions, ranging from annoying to life-threatening. Many arthropod products are also capable of inciting allergic responses in sensitized persons. In recent years, bites and stings have gained greater attention owing to increased concern about disease transmission. A common hypersensitivity response to arthropod bites, stings, and products is papular urticaria. This eruption occurs primarily in children, who eventually "outgrow" this disease, probably through desensitization after multiple arthropod exposures. Papular urticaria is most often caused by fleas or bedbugs, but virtually any arthropod is capable of inducing such a reaction. Two arthropod classes of medical importance are the Arachnida (spiders, scorpions, ticks, and mites) and the Insecta (lice, fleas, bedbugs, flies, bees, and ants). Animals in these two classes are probably responsible for more morbidity and mortality worldwide than are any other group of venomous creatures. In general, the diagnosis of arthropod bites and stings is dependent on maintenance of a high index of suspicion and familiarity with the arthropod fauna not only in one's region of practice, but also in the travel regions of one's patients. (J Am Acad Dermatol 2004;50:819-42.)

Learning objective: At the completion of this learning activity, participants should be familiar with the clinical manifestations caused by a variety of arthropods as well as the treatment and possible sequelae of arthropod attacks.

Since time immemorial, insects and related arthropods have been a source of nuisance, economic loss, and illness. Although arthropods are invaluable members of the animal kingdom, their bites and stings may cause severe allergic reactions and transmit disease.¹⁻⁴

Papular urticaria is a term used to describe a chronic or recurrent eruption of pruritic papules, often grouped in irregular clusters, frequently seasonal in incidence, and affecting predominantly children between the ages of 2 and 7 years.^{5,6} Adult cases are seen but are less common than childhood cases. Many causes were attributed to papular urticaria in the late 19th century and early to mid 20th century.⁷ We now believe that a hypersensitivity to arthropod bites is the principal cause.⁸

The diagnosis of insect bite reactions may be

difficult, partly because of mimicry of other clinical conditions and partly because of the lack of history of recent contact with an appropriate arthropod. One can sometimes recognize patterns of insect bites and stings, including the diffuse eruption of papular urticaria. Often, the correct diagnosis is suspected on clinical grounds; histologic examination is usually helpful.

PAPULAR URTICARIA

Papular urticaria was originally described in 1813 by Bateman.⁹ The condition consists of small, 3- to 10-mm diameter, pruritic, urticarial papules, sometimes surmounted by a vesicle, that are present on exposed areas. More persistent than typical urticaria, the papules may last from weeks to months and, in some cases, years.^{10,11} They form in clusters and are characteristically distributed on the extensor surfaces of the arms and legs^{5,12-14}; however, location is dependent on the arthropod involved.^{5,15} The genital, perianal, and axillary regions are usually uninvolved.¹² Excruciating pruritus frequently leads to excoriations, which may become secondarily impetiginized.^{16,17} The lesions generally persist for 2 to 10 days and may result in temporary hyperpigmentation once they resolve.⁵

From the Department of Dermatology, New Jersey Medical School
Funding sources: None.

Conflict of interest: None identified.

Reprint requests: R. A. Schwartz, MD, MPH, Dermatology, New Jersey Medical School, 185 S Orange Ave, Newark, NJ 07103-2714. E-mail: roschwar@umdnj.edu.

0190-9622/\$30.00

© 2004 by the American Academy of Dermatology, Inc.

doi:10.1016/j.jaad.2003.12.019

Etiology

For decades, the cause of papular urticaria has been debated. Often, infants and adults who live in the same household as the patient have no signs of the illness. Many believed that if the disease were caused by some parasite, all members of a household would be affected. Frequently, if the papules were thought to be caused by a biting insect, no such parasite could be found. Suspected causes included digestive disturbances and food allergies, psychologic factors, nasopharyngeal infections, and parasites (including arthropods).¹⁸⁻²⁰

The role of arthropods in papular urticaria gradually gained support because of several observations: the lesions usually appeared in the summer months; the disease was more common in lower socioeconomic groups; papular urticaria was seen with greater frequency among households with pets; and most important, the disease was cured simply by admission to a hospital.¹² The histologic appearance of papular urticaria was identical to that of the eruptions of persistent insect bite reactions, a finding that lent further credence to the idea that arthropods were the cause of papular urticaria.¹⁶

The primary lesion of papular urticaria is an erythematous wheal, which is followed by the formation of a firm, brownish-red papule.²¹ Because papular urticaria is an allergic hypersensitivity reaction to arthropod bites, patients with the condition must be previously sensitized to parasitic antigens. Although cases have been described in infants as young as 2 weeks old, papular urticaria is not often seen in neonates.⁵ Most infants are not sufficiently exposed to biting insects to develop a hypersensitivity response. Experiments have shown that with repeated exposure to antigen, hyposensitization takes place, and children "outgrow" the condition.²¹ The adolescent response to an insect bite is the same as that of most adults: a transient wheal develops, but no persistent papule forms.

It is clear that papular urticaria can be produced by many different parasites.²² The most commonly implicated are the cat flea (*Ctenocephalides felis*), the dog flea (*C. canis*), the human flea (*Pulex irritans*), and the bedbug (*Cimex lectularius*).^{12,19,23-29} Other arthropods capable of producing papular urticaria include mosquitoes and various species of mites.³⁰⁻³⁸

Histology

In papular urticaria, one sees a localized perivascular infiltrate with lymphocytes, histiocytes, eosinophils, and mast cells in the upper dermis, variable edema between collagen fibers, and a light scattering of eosinophils and mast cells away from vessels

in the upper and mid dermis.³⁹ In the epidermis overlying the most marked and superficial perivascular infiltrate, there is spongiosis with exocytosis and vesicle formation. In older excoriated lesions, the histologic changes are usually modified by the effects of scratching, with the development of epidermal necrosis, crusting, and a dermal infiltrate with neutrophils and more abundant lymphocytes, making histologic diagnosis more difficult. Whenever possible, one should subject to biopsy only newly formed lesions that are not excoriated.^{16,40} In a histopathologic study of 30 patients with papular urticaria, T lymphocytes (CD45RO, CD3) and macrophages (CD68) were present in all cases, while B lymphocytes (CD20) and dendritic antigen-presenting cells (S100) were entirely absent.⁴¹ Immunofluorescence staining for the deposition of immunoglobulin (Ig) A, IgG, IgM, C3, and fibrin was negative in all cases.⁴¹

Differential diagnosis

Papular urticaria may be mistaken for varicella (chickenpox) in its early stages, scabies, prurigo simplex, "true" urticaria, and delusions of parasitosis.^{42,43} Other lesions that should be considered include atopic dermatitis, papular drug reaction, id reaction, miliaria rubra, allergic contact dermatitis, and papulovesicular polymorphous light eruption.⁵ A thorough history taking and the distribution of the rash will aid in the diagnosis.

Treatment

The ideal treatment for papular urticaria is identification and removal of its cause. In some instances, such a response may be difficult, if not impossible, and patients should undergo treatment for symptoms while the source of the rash is sought. We advocate mild topical steroids and systemic antihistamines for control of pruritus. Secondary infection warrants the use of oral antibiotics. Disinfection of all pets, along with fumigation of the home, may produce a dramatic cure.^{26,44-46} Patients should apply insect repellent to the skin before they go outdoors.

OTHER REACTIONS TO ARTHROPOD BITES AND STINGS

All arthropods are invertebrates with chitinous exoskeletons, bilateral symmetry, true segmentation, and jointed true appendages that vary from few to many.⁴⁷ Two classes of importance are arachnids (Arachnida: spiders, scorpions, ticks, and mites) and insects (Insecta: lice, fleas, bedbugs, flies, bees, and ants). Centipedes and millipedes are members of the classes Chilopoda and Diplopoda, respectively. Arthropods produce parasitic disease, either by living

Table I. Arthropods and associated illnesses

Arthropod	Examples of associated illnesses
Insecta	
Lice	Typhus, trench fever, relapsing fever
Fleas*	Bubonic plague, typhus, tungiasis
Bedbugs*	Pruritic papules, possibility of HBV transmission
Flies, mosquitoes*	Cutaneous myiasis, malaria, yellow fever, dengue fever, viral encephalitis, onchocerciasis, leishmaniasis, sleeping sickness, West Nile fever
Bees, wasps, ants	Local reactions, anaphylaxis
Reduviid bugs	Chagas disease, papulobullous reactions, anaphylaxis
Arachnida	
Spiders	"Necrotic arachnidism," paralysis
Scorpions	Local tissue damage, neurotoxicity, cardiorespiratory collapse
Ticks	Granuloma formation, Lyme borreliosis, Rocky Mountain spotted fever, tick paralysis, Colorado tick fever, babesiosis, ehrlichiosis, Q fever, tularemia
Mites*	Hypersensitivity dermatitis, scrub typhus, scabies, possibility of role in rosacea
Others	
Centipedes, millipedes	Local tissue damage, "mahogany" stain

*Commonly cause papular urticaria.

permanently on the skin, as do scabies mites, or by transiently contacting the skin for feeding, as do lice. In both cases, irritant or allergic reactions occur in the human host. Pruritus often leads to secondary bacterial infection. Seemingly innocent insect bites may actually foretell more serious bacterial, rickettsial, viral, or parasitic disease (Table I).

ARACHNIDS (ARACHNIDA)

The three medically important orders of Arachnida are Araneae (spiders), Scorpiones (scorpions), and Acari (ticks and mites). Arachnids are distinguished from insects in that the adults have no wings or antennae and have four pairs of legs and two body segments.

Spiders

Spiders are important and useful members of the animal kingdom. While all spiders are harmful to



Fig 1. *Loxosceles reclusa* (brown recluse spider). A characteristic "violin" or "fiddle" marking appears on the head and thorax. (Courtesy of Dr. Robert G. Breene, American Tarantula Society, South Padre Island, Texas.)

their prey, few are dangerous to human beings, and even fewer are capable of causing significant morbidity or mortality.⁴⁸⁻⁵² Within the United States, the genera *Loxosceles* and *Latrodectus* include the primary species whose venoms produce significant toxic effects in humans.

Spiders of the genus *Loxosceles* have earned the names "fiddleback spider" and "violin spider" because of a dark brown marking in the shape of a violin on the head and thorax (Fig 1). Bites of the brown recluse spider (*Loxosceles reclusa*) vary from mild, local reactions to severe ulcerative necrosis with eschar formation, known as necrotic arachnidism.⁵²⁻⁶⁹ A transient erythema may be followed by vesiculation, with necrosis in 3 or 4 days and eschar formation between the fifth and seventh days.^{70,71} The bite often appears as a central blister with mottling and a blanched halo with surrounding erythema.⁷² The lesion may mimic erythema migrans of Lyme disease or pyoderma gangrenosum when ulcerated.^{73,74} Microscopic examination of an early bite site reveals a neutrophilic perivascularitis with hemorrhage and edema; older ones show epidermal necrosis and ulceration with arterial wall necrosis and a prominent eosinophilic infiltrate.⁶⁷ Lesions from other arthropod species and a variety of medical conditions may mimic bites of the brown recluse spider. There are reports of both a chemical burn and a cutaneous anthrax infection being mistaken for bites of the brown recluse spider.^{75,76} This potential for misdiagnosis has led to the development of a sensitive enzyme-linked immunosorbent assay for *Loxosceles* species venom that may eventually have useful clinical applications.⁷⁷

The brown recluse is a nonaggressive spider and will seek out shelter in undisturbed places, such as attics, closets, and storage areas for bedding and

clothing. Although the natural habitat for these spiders is outdoors, heated homes have allowed them to exist in more northern climates. Humans may be bitten after donning clothing that has recently been taken out of storage.¹ While the brown recluse is most abundant in the Midwest, it has been identified from Maine to northern Florida and southern California, and from southern Texas north to Nebraska and east to eastern Tennessee.⁵⁴ General treatment measures include cleansing the bite site and applying cold compresses. Patients should also receive mild analgesics to control pain. A significant percentage of patients may need antibiotics after envenomation for the treatment of secondary infection. Warm compresses and strenuous exercise are to be avoided.¹ Although *Loxosceles* antivenins have been developed and are frequently used in South America, little evidence supports their effectiveness, particularly against local effects.⁷⁸ As with any arthropod attack, tetanus prophylaxis should also be considered following brown recluse envenomation.

The predominant cause of necrotic arachnidism in the Pacific Northwest of the United States is the hobo spider or "aggressive house" spider (*Tegenaria agrestis*).⁷⁹ The local effects of envenomation by the hobo spider are similar to those caused by the brown recluse.⁸⁰ The bite reaction may range from mild to serious. The initial bite is often painless, and induration of the site usually develops within 30 minutes. An erythematous area up to 15 centimeters in diameter may develop around the site. Blisters often develop during the first 36 hours and may rupture, producing a serous exudate. In cases of severe reaction, an eschar may form at the wound site, with necrosis and sloughing of the underlying tissue. Although wounds usually heal within 45 days, bites in fatty tissue may take up to 3 years to resolve. The most common systemic effect of a hobo spider bite is a severe headache that develops within minutes to hours and can persist for up to 1 week.⁸¹ Other symptoms may include nausea, fatigue, and memory impairment. Although quite rare, death can occur owing to severe systemic effects, including aplastic anemia.⁸¹

A member of the same family as the Australian funnel-web spider, the hobo spider is native to Europe but was introduced into the Seattle area during the 1920s or 1930s.⁸² The hobo spider can now be found in an area ranging from the Alaskan panhandle to Utah.⁸² Although *Loxosceles* species are not found in this geographic distribution, bites from hobo spiders are often mistaken for brown recluse bites.⁸³ These spiders, which build funnel-shaped webs in crawl spaces, basements, and wood piles, are brown with a gray herringbone pattern on the

abdomen.^{84,85} Most bites occur from July to September, when the more venomous male spiders are seeking mates.⁸⁵ The wearing of gloves and other protective clothing while handling firewood or working in crawl spaces may help prevent bites. Recommended treatment for hobo spider bites is the same as that for brown recluse bites, although no hobo spider antivenin is available.

Like the brown recluse, the maligned black widow is a shy creature that bites only when provoked. Bites of the southern black widow spider (*Latrodectus mactans*), which may be painful, are usually associated with mild dermatologic manifestations.⁷² Local erythema, sweating, and piloerection may appear at the wound site within the first half hour, and urticaria and cyanosis may also occur at the bite site.⁸⁶ Black widow venom causes depletion of acetylcholine at motor nerve endings and release of catecholamine at adrenergic nerve endings.^{87,88} Consequently, black widow bites may produce agonizing abdominal pain and muscle spasm, which may mimic an acute abdomen.⁸⁹ Other signs and symptoms include headache, paresthesias, nausea, vomiting, hypertension, and sometimes paralysis; fortunately, death is not common.^{87,88,90} Black widow bite may be misdiagnosed, on the basis of the spectrum of symptoms, as drug withdrawal, appendicitis, meningitis, or tetanus, to name a few.⁸⁹

Most of the 26 species of widow spiders are jet-black and often can be identified from their characteristic red "hourglass" marking on the undersides of their abdomens (Fig 2).⁷² Members of the *Latrodectus* genus are trapping spiders, which spin webs and await their prey. Webs are in protected areas, such as the undersides of eaves and the angles of doors and windows. Because webs can be found around outdoor toilet seats, bites may occur on or near the genitalia.¹ Of the five species of widow spiders found in the United States, *Latrodectus mactans* is most common, ranging from the South to southern New England and west to California and Oregon.¹ Current treatments for black widow envenomation include intravenous calcium gluconate, analgesics, and *L mactans* antivenin for severe cases.^{66,86}

Scorpions

Scorpions are terrestrial arachnids that are easily recognized and well known for their stinging propensities. A bulbous sac and pointed stinger at the end of their tail-like abdomens are characteristic. Scorpions also possess strong, lobsterlike pedipalps for grasping their prey. Within the United States, scorpions are of medical interest primarily in the arid areas of the Southwest.⁹¹⁻⁹⁴ The main concern about



Fig 2. A widow spider, *Latrodectus indistinctus*. (Courtesy of Dr. Ansie Dippenaar, Agricultural Research Council, Pretoria, South Africa.)

scorpion envenomation, although capable of producing significant local wounds, is the potential for serious, even lethal, cardiovascular complications.^{47,95-102} The scorpion of primary concern in the United States is *Centruroides exilicauda* (formerly *Centruroides sculpturatus*), whose sting is potentially fatal. In general, scorpion stings produce an immediate, sharp, burning pain that may be followed by numbness extending beyond the sting site. Regional lymph node swelling may also occur. Less often, ecchymosis and lymphangitis develop.¹⁰³ *Centruroides exilicauda* is a small scorpion, ranging from 1.3 to 7.6 cm in length, depending on maturity.¹⁰³ It possesses a small spine, or tubercle, at the base of its stinger, a feature common to *Centruroides* species, which may help distinguish it from other species of scorpion.^{91,98} *C exilicauda* possesses a powerful neurotoxin capable of producing muscle spasticity, excessive salivation, nystagmus, blurred vision, respiratory distress, and slurred speech in its human victims.^{50,94,96-98,103-105} Untreated stings may be fatal in infants and young children; death is less common in adults.⁹¹

Scorpions are most common in arid regions, including the southwestern United States and northern Africa. Nocturnal creatures, they seek shelter under

stones and bark during the day. Despite their fearsome appearance, scorpions are shy and sting humans only in defense.⁹² Stings occur when putting on shoes or clothing that were in storage or when walking barefoot in scorpion-infested areas.⁹⁵ Because scorpions are commonly found underneath tabletops, attempts to move tables may also result in stings. Treatment for mild envenomation is largely symptomatic. Analgesics and local ice packs may suffice. However, any child stung by a scorpion, especially one identified as *C exilicauda*, should be admitted to a pediatric intensive care unit, where respiratory, cardiac, and neurologic status can be monitored closely.¹⁰³ After life-supporting measures are instituted, specific antivenin is the treatment of choice for severe envenomations.^{95,100} Studies indicate that *C exilicauda* antivenin is relatively safe, with a low incidence of anaphylactic reaction after infusion.¹⁰⁶ Although self-limited serum sickness is common after antivenin infusion, it is easily managed with antihistamines and corticosteroids.¹⁰⁶

Mites

Mites have long been recognized as a cause of dermatitis. Mites injure the skin with their feeding habits and are vectors of a number of important diseases. They are easily distinguished from other arachnids by the possession of a distinct gnathosoma (capitulum with the mouthparts) and the lack of a division between the abdomen and cephalothorax.¹⁰⁷ Mites of most interest to the clinician are the follicle, food, fowl, grain, harvest, murine, and scabies mites.^{47,108} With the exception of *Demodex* and scabies mites, they do not burrow and usually drop off after feeding. All mites may produce pruritus or allergic reactions through salivary proteins deposited during feeding.⁴⁷ Generally, lesions caused by mites are pruritic, somewhat erythematous eruptions composed of papules that may or may not be associated with a wheal. Each papule, usually 1-10 millimeters in diameter, may have at its center a small punctum or vesicle.¹⁰⁹ Aside from eliminating the causative species, treatment of mite-induced dermatoses includes the use of topical antipruritics, such as those containing menthol, camphor, or pramoxine; oral antihistamines are helpful for nocturnal pruritus.

The *Demodex* mite, a type of follicle mite, can be found in normal hair follicles and sebaceous glands.¹¹⁰ The mites are wormlike in appearance and approximately 0.4 mm long (Fig 3). After copulation, the mites move downward into the hair follicle or sebaceous gland orifice, where they feed on sebum. *Demodex* mites are most often found on the nose, cheeks, and forehead but may also occur

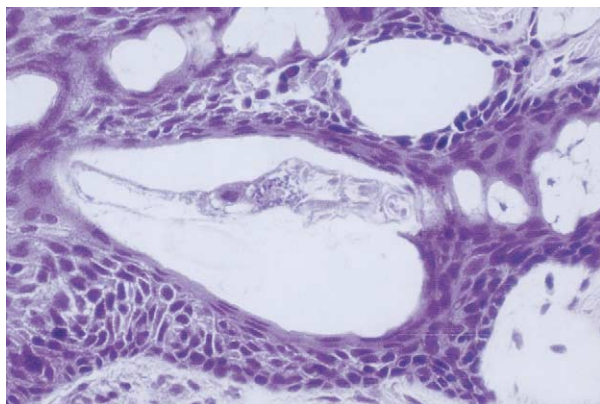

Fig 3. *Demodex* mite within a biopsy specimen obtained from the face. (Hematoxylin-eosin stain; original magnification $\times 400$.)

on the neck and chest.¹⁰⁷ They have been implicated as an etiologic agent of rosacea, possibly through an immunologic response.^{47,111,112} *Demodex* mites have also been associated with pityriasis folliculorum, a rough, sandpaper-like eruption of the face with flushing and follicular plugging.^{107,110} However, no study has definitively linked *Demodex* mites with human disease.

Among several species of mites that infest food is the cheese mite *Glyciphagus*.⁴⁷ Other mites are commonly known to infest flour, sugar, dried meats and vegetables, grains, cereals, and feathers used as stuffing for pillows and mattresses. These parasites crawl onto the exposed skin of persons who handle food, migrating under the scales of the stratum corneum or through cracks in the epidermis. The resulting dermatitis is probably caused by a hypersensitivity to the mites and their products, as they do not feed on blood. Tiny, erythematous papulovesicles and pustules occur on exposed surfaces such as the hands, arms, and face, and pruritus may be intense.¹⁰⁷ An occupational history, along with skin scrapings that show the mite, allows correct identification of the species.

"House dust" mites are worldwide in distribution and include the species *Dermatophagoides pteronyssinus*, *D farinae*, *D avium*, *D americanum*, and *Euroglyphus maynei*. These mites are free-living on the skin of mammals and birds, and are often found in human dwellings, where they are hypothesized to feed on human skin scales and other forms of detritus. Carpets, mattresses, and upholstery are the major breeding sites within homes.¹¹³ Allergens are in the exoskeletons and feces of living and dead mites; therefore, relief from mite eradication may not be immediate. The definitive role of house dust mites in atopic dermatitis and other eczemas is still in question.¹⁰⁷ When feasible, carpets should be replaced

with wood or tile floors, and curtains with blinds. The prevalence of live mites fluctuates seasonally, with the highest levels occurring during humid summer months, which are more favorable for breeding and survival.¹¹³ Reducing the relative humidity within the home may keep mite populations under control.

Office workers, homemakers, and bird fanciers may be affected by mites that infest birds, especially pigeons, that have nests near air conditioner intake ducts. *Dermanyssus gallinae* and *D avium* are most often implicated.⁴⁷ *Ornithonyssus sylviarum* is an uncommon fowl mite that may harbor and transmit western equine encephalitis virus.^{47,111} *Pyemotes ventricosus* is a grain mite that infests both animals and human beings, occasionally producing epidemics after exposure to hay, grains, grasses, or straw.¹¹⁴ The eruption may be generalized, with the forearms, trunk, and neck being extensively involved.²⁸ Affected patients may develop fever, diarrhea, anorexia, and malaise. However, the specific salivary component responsible for these constitutional symptoms is unknown. Clinically, the lesions vary from bright red macules to varicelliform papulovesicles.¹¹⁵

Perhaps the most common mite to attack humans in the United States is the chigger, sometimes called "harvest mites" or "red bugs." Chiggers are the larval form of mites in the Trombiculidae family, with the most common species being *Eutrombicula alfreddugèsi*.^{38,107} Contact with the mite usually occurs during summer and fall, when outdoor activities are maximal. The gravid female mite lays eggs in the soil, and the red chigger larvae emerge and crawl in search of a suitable host. The larvae insert their feeding mouthparts into the epidermis, but rather than taking a blood meal, they suck up lymph and tissue dissolved by the mite's proteolytic saliva. Frequently, the only signs of exposure are intensely pruritic, 1- to 2-mm-diameter papules on the ankles, legs, or belt line, since the bright red mites typically fall off after feeding.^{47,114,116} The bite is not felt, and pruritus begins 3-24 hours later. The number of new eruptions may increase for 2 days, and although the chigger is not present, the papules may persist for up to three weeks.¹⁰⁷ In some parts of the world, species of *Trombicula* carry the bacterium *Rickettsia tsutsugamushi*, the causative agent of scrub typhus.^{38,47}

Persons working in areas commonly inhabited by rats and mice (groceries, granaries, restaurants, storehouses) may be affected by murine mites.^{117,118} Like the reactions caused by most mites, those produced by murine mites are pruritic, urticarial papules that may be confused with flea bites or scabies.

Allodermanyssus sanguineus, the house mouse mite, is a vector of rickettsialpox.⁴⁷ *Ornithonyssus bacoti*, although called the tropical rat mite, can be found on several species of rat in both temperate and tropical regions. The initial outbreak of this mite as a pest to man was coincident with a large increase in the number of rats in the early 1920s.¹¹⁷ When the usual host is not in abundance, the mites seek out other prey, such as human beings. They tend to accumulate near areas of warmth, such as crevices near heaters, radiators, stoves, and the backs of television sets.¹⁰⁷ The bites, which are painful and very pruritic, appear as grouped, 4-mm-diameter papules. The face, hands, ankles, and parts of the body where clothing fits tightly are the areas most frequently involved.^{115,117} Treatment is centered on eradication of the rodent reservoir.

Dogs, cats, and rabbits frequently harbor the non-burrowing mite *Cheyletiella*.¹¹⁸⁻¹²¹ In general, *C yasguri* is the species found on dogs, while *C blakei* and *C parasitovorax* are associated with cats and rabbits, respectively.¹¹⁸⁻¹²³ All three of these mite species have been associated with human dermatoses.¹¹⁷ Even heavily infested pets will remain symptom-free, hence the term *walking dandruff*. Although the pet is asymptomatic, the person holding the pet experiences marked pruritus when the mites feed on her or his skin; however, unlike scabietic mites, which burrow into the skin, these mites, like most, bite and fall off, rapidly returning to their animal host. The mites are highly contagious, especially among young host animals. Human eruptions vary from a mild, pruritic, papular rash to a severe response with blister formation. Papules and vesicles may quickly evolve into pustules, which become necrotic.¹¹⁷ The eruption is usually symmetric and occurs in areas with the greatest contact with the pet: the inner arms, chest, and abdomen. Since the mite is almost never found on the patient, the diagnosis is made by means of microscopic examination of scrapings from the animal's fur. Human beings should undergo treatment for their symptoms. With the cure of pets, the rash should subside within a few weeks. Dogs and cats must undergo thorough treatment, usually with the help of a veterinarian.¹²⁴⁻

126

Scabies has been a scourge among humans for thousands of years. Descriptions of this highly pruritic affliction can be found in ancient writings from the Greeks, Egyptians, Romans, and medieval Europeans. Historically, epidemics of scabies occurred during times of war, famine, and overcrowding. Scabies was also endemic in areas of poor sanitation, such as mental institutions and other long-term-care facilities. In recent times, scabies has resurged, es-

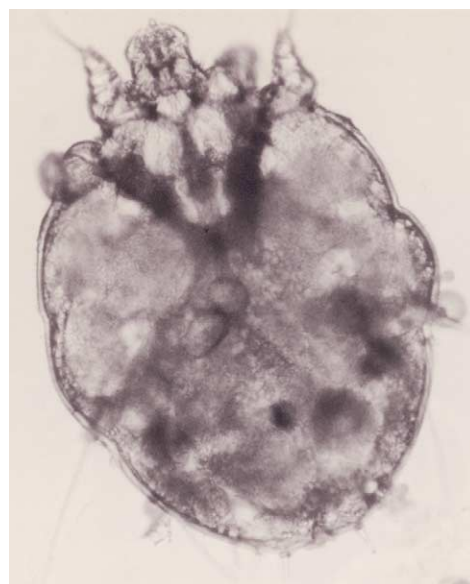

Fig 4. Adult gravid female *Sarcoptes scabiei* mite. (Original magnification $\times 100$.)

pecially among those persons infected with HIV. Because of its highly contagious nature, scabies continues to be a considerable source of morbidity. The condition is caused by the mite *Sarcoptes scabiei*, var. *hominis*, the adult being barely visible to the naked eye (Fig 4).¹²⁷⁻¹³³ The organism is an obligate parasite, requiring an appropriate host for survival. The mites subsist on a diet of dissolved human tissue but do not feed on blood.

Human scabies is transmitted mainly by direct personal or sexual contact and, less often, by contact with infested bedding or clothing.¹³⁴⁻¹⁴³ While the mites cannot fly or jump, they can crawl as fast as 2.5 cm/min on warm skin.¹³⁸ After mating on the surface of the skin, the gravid female mite dissolves the stratum corneum with proteolytic secretions; then, using her jaws and cutting claws on the forelegs, burrows headfirst into the skin.¹²⁹ Eggs are laid, at the rate of 2 to 3 per day, as she travels forward; up to 40 ova may be produced by a single mite. Young mites develop quickly, leaving the burrows to enter hair follicles and skin folds in which to hide and feed. Mature adults are formed in 10 to 14 days,¹³⁸ and mating then takes place on the skin surface to begin a new cycle of burrowing and egg laying. The average infected adult human has 10 to 15 live adult female mites on his or her body at any given time.¹³⁸

The disease is characterized by severe pruritus that is often worse at night. The characteristic primary lesion is the burrow. It is formed by the female mite and appears as a white or gray threadlike, linear, wavy papule with a small vesicle at one end and is most often found in the interdigital spaces of

the hand, on the flexor surfaces of the wrists and elbows, on the areola in women, and on the penis, scrotum, umbilicus, and belt line.¹³⁴⁻¹³⁷ Secondary papules, pustules, vesicles, and excoriations are usually evident. These secondary lesions are more numerous and prominent than burrows, especially when the infestation has been present for some time.¹²⁷ The rash does not correlate well with the distribution of the adult mites; it is possible that the secondary lesions are the result of an immune response to the immature mites within the hair follicles. The intensely pruritic eruption begins 10 to 30 days after the onset of infestation.^{134,138,144}

While scabietic lesions are uncommon above the neck in children and adults, infants may have involvement of the face. Neonates and infants may present with extensive, crusted, erythematous papules and pustules. Burrows, common in adult patients, can also be seen. Infected infants may display irritability and poor feeding.¹²⁹ Scabies in an infant usually means that a close adult contact is the source of the infection.

Norwegian or *crusted scabies* is used to describe heavy infestations, with severe cutaneous crusting and hundreds to thousands of adult mites on a patient's body.^{127,138,144-146} The term *Norwegian scabies* was first used in 1848 to describe severe scabietic infestations in patients with leprosy.¹⁴⁴ Patients with this form of scabies are usually immunocompromised owing to some underlying genetic or medical defect.¹²⁷ In contrast to conventional scabies, erythematous papules and burrows may be limited or absent, and pruritus is variable. The crusted lesions, teeming with adult mites, may be seen in the head and neck and, in homosexual men, on the buttocks and perianal regions.¹²⁹ Norwegian scabies is most common in homeless AIDS patients, who have little or no access to care; in neonates, who are relatively immunocompromised; and in debilitated, neglected, nursing home residents. Highly contagious hospitalized or institutionalized patients with Norwegian scabies may be the source of epidemics among medical personnel.¹²⁷

Scabies should be suspected in any patient with pruritus. Proof of the infestation may be achieved by visualizing the mite, its ova, or its excreta (scybala) (Fig 5). One method of scabies diagnosis is skin scraping. An oil-covered scalpel blade should be scraped across burrows; the oil helps scraped material adhere to the blade. Scrapings can then be placed on a slide with a coverslip for microscopic examination. The best sites for examination are new, nonexcoriated burrows in the interdigital areas of the hand.¹²⁹ Because few mites may be present, repeated scrapings are often necessary. Another



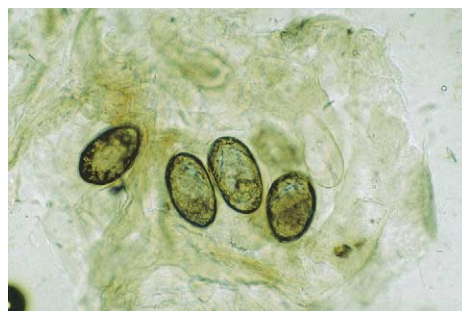

Fig 5. Ova of *Sarcoptes scabiei* mite. (Original magnification $\times 400$.)

method of detecting scabies is videodermatoscopy. Videodermatoscopy has been demonstrated to be an effective and sensitive diagnostic tool, allowing for noninvasive, in vivo visualization of the skin at magnifications of up to 600 times to detect signs of infestation (mites, eggs, and feces).¹⁴⁷⁻¹⁴⁹ Videodermatoscopy can be utilized for primary diagnosis, posttherapy follow-up, and screening of family members.¹⁴⁷⁻¹⁴⁹ It is particularly useful in cases of nonspecific clinical findings. Because the technique is painless, it has a high compliance rate, especially in children, who may refuse skin scraping.¹⁴⁷⁻¹⁴⁹

Treatment of scabies involves the control of symptoms and secondary infections, and eradication of the mites themselves. Pramoxine-containing lotions can be used to control pruritus, and somniferous doses of oral antihistamines may be needed. One should employ oral antibiotics for secondary bacterial infection. Destruction of the mites can be accomplished with a number of different agents.¹²⁸ Topical antiscabietic agents that have been used include sulfur compounds, benzyl benzoate, crota-miton, lindane, malathion, permethrin, and ivermectin. Lindane was the primary treatment for several decades and was effective and reliable.¹⁵⁰ Rare cases of seizure, coma, and even death resulted in some patients, particularly infants, because of the neurotoxic properties of lindane.¹⁵⁰ Permethrin, a synthetic pyrethrin-like compound, is now preferred over lindane as an antiscabietic agent.¹⁵¹ Permethrin has little transcutaneous absorption and has proven effective, even in cases of lindane-resistant scabies.¹⁵¹ A bedtime application of 5% permethrin should be used over all skin surfaces, especially the fingernails, waist, and genitalia.¹²⁹ The cream should be washed off in the morning. All family members, regardless of symptoms, should undergo treatment at the same time as the patient. We instruct the patient and symptomatic household members to repeat the application 1 week later. In addition, all clothes and bedding must be washed in hot water.

In our experience, treatment failures have arisen from poor patient understanding. Another treatment for scabies is topical precipitated sulfur. Although not commonly used in the United States, 5% to 10% topical precipitated sulfur in petrolatum has also proven to be a safe and effective antiscabietic agent.¹⁵² It is used in many parts of the world where other agents are either unavailable or prohibitively expensive, and its favorable safety profile makes it particularly useful in children.¹⁵² One barrier to the compliance of treatment with sulfur is its foul odor.¹⁵²

Treatment of crusted or Norwegian scabies is often difficult. Hyperkeratosis often prevents adequate penetration of topical scabicides. In addition, immunosuppression hinders the host's ability to eliminate the mites. Treatment failures are frequent in cases of crusted scabies, even with the use of adjunctive keratolytics to improve penetration of topical antiscabietics. Repeated daily applications and the sequential use of several agents are often necessary to eliminate the mites. Relapses can occur from untreated areas, such as the scalp and subungal regions. Studies have shown that ivermectin, an anthelmintic and drug of choice for onchocerciasis (African river blindness), may be effective as a single oral dose (150-200 $\mu\text{g}/\text{kg}$) in the treatment of scabies, including cases of crusted scabies in the setting of HIV infection.^{146,153-155} Oral ivermectin is easily and rapidly administered and effectively treats all cutaneous surfaces. Although it is generally well tolerated, there have been rare reports of deaths following administration of oral ivermectin for scabies, particularly in elderly patients.¹⁴⁵

Although mites are species-specific, mites from one species of mammal may occasionally transfer to another species. Not uncommon is infection of humans working with domesticated animals. This transference has led to terms like *pig handler's itch* (pig scabies) and *cavalryman's itch* (equine scabies) to describe the subsequent irritation.¹⁵⁶ Families may acquire canine scabies when a puppy is brought into the home. The distribution of lesions on humans infected with dog scabies is distinctively different from that of the human variety. A child that hugs an infested family pet will make greatest contact with his trunk and arms; for this reason, most eruptions of canine scabies are seen in this very distribution. Characteristically, it spares the hands.¹⁵⁷ Canine scabies manifests itself within 24 to 96 hours and is generally self-limiting in humans, since the mites cannot complete their life cycle and therefore do not survive for more than a few days on the foreign host.^{156,158} For those patients unwilling to wait for canine scabies to resolve on its own, 5% permethrin

applied topically is the treatment of choice.¹⁵⁸ The assistance of a veterinarian is recommended for treating the pet.

Ticks

Of the approximately 800 known species of ticks, nearly 100 species are capable of transmitting bacterial, viral, and protozoal agents to humans. Worldwide, ticks are important vectors of systemic disease. In the United States, they are probably responsible for the transmission of more vector-borne diseases than any other agent.¹⁵⁹ Ticks ingest blood from a diversity of vertebrate hosts: reptiles, birds, and mammals, including humans.^{109,159-165}

Humans often become infested by their association with domestic animals, such as cats and dogs, or by their contact with tall grass or brush that harbors the unfed ticks, waiting to attach to a passing host. Ticks are attracted to the smell of sweat, the color white, and body heat.¹⁶⁰ A tick that has attached itself to a host will not bite immediately but may spend up to 24 hours on a host in search of a protected site to feed, such as a skinfold or the hairline.¹⁶² Using specialized mouthparts, ticks will engorge themselves with the host's blood. When full, they drop off. This period of feeding may last from 2 hours to 7 days (Fig 6).¹⁶⁰

Tick bites are not painful, as an anesthetic and anticoagulant substance is introduced.¹⁶² Ticks are sometimes seen or, more often, felt by a person while scratching or bathing.¹⁰⁹ Tick bites may induce foreign body and hypersensitivity reactions.⁴⁷ Rarely, delayed hypersensitivity reactions occur, with fever, pruritus, and urticaria.¹⁶⁰ A red papule, which may or may not be pruritic, is usually seen at the bite site.¹⁶³ This papule can progress to local swelling and erythema.¹⁰⁹ A cellular reaction can lead to induration and nodularity after a few days. Granulomatous foreign body reactions occur when mouthparts are retained in the patient's skin after vigorous attempts at removal of the tick.¹⁶² Chronic tick bite granulomas present diagnostic problems and may persist for years.¹⁶⁴⁻¹⁶⁶

Bites occur most often in the spring and summer, coinciding with the life cycle of the tick. Many different species are responsible for local tick bite reactions and transmission of disease. In the United States, *Ixodes scapularis* (deer tick), *Dermacentor andersoni* (American wood tick), and *D. variabilis* (American dog tick) are most common.⁴⁹ Among diseases transmitted by ticks are Lyme disease, ehrlichiosis, and babesiosis (*Ixodes scapularis*)¹⁶⁷⁻¹⁶⁹; Rocky Mountain spotted fever (*Dermacentor variabilis* and *D. andersoni*)^{169,170}; and Colorado tick fever, Q fever, and tularemia (*D. andersoni*).^{47,109,169}



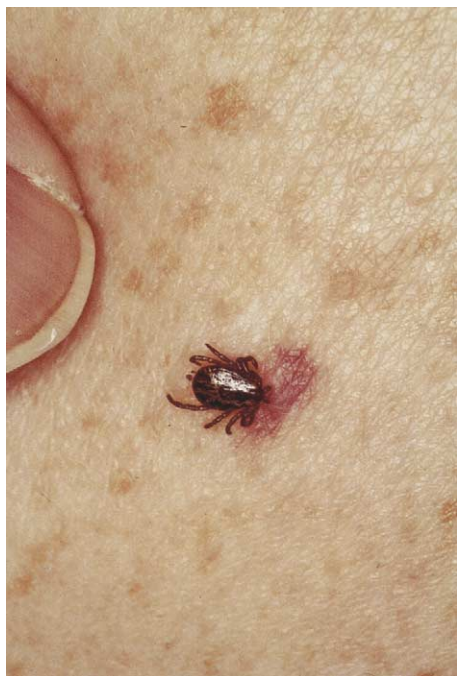

Fig 6. *Dermacentor* tick feeding on skin.

Lyme borreliosis, or Lyme disease, was first described during an epidemic of arthritis in 1975, in the areas surrounding Old Lyme, Connecticut.¹⁷¹ Not until 1982 was the causative agent, the spirochete *Borrelia burgdorferi*, identified.^{159,172-180} Several species have been identified within the *B burgdorferi sensu lato* complex that are capable of causing Lyme disease. *B burgdorferi sensu stricto* is found in the United States and Europe.^{169,171} *B garinii* and *B afzelii* are found in Europe and Japan.^{169,171} *B japonica* has been suggested as a possible cause of Lyme disease in Japan.¹⁸¹ Lyme disease is widely distributed throughout the northern hemisphere and has emerged as the leading vector-borne disease in the United States.¹⁸²⁻¹⁸⁴ From 1992 to 2000, the reported incidence of Lyme disease doubled.¹⁸² In 2000, 17,730 cases were reported to the Centers for Disease Control.¹⁸² The northeastern, mid-Atlantic, and north central regions of the United States have the highest reported incidence.¹⁸⁵

B burgdorferi is spread mainly by Ixodidae ticks.¹⁸⁴ Within the continental United States, most cases of Lyme borreliosis are caused by bites of the ticks *Ixodes scapularis* and *Dermacentor variabilis* on the East Coast, and by *I pacificus* on the West Coast.¹⁶⁹ *I dammini* was thought to be closely related to *I scapularis*, but they are now considered the same species, *I scapularis*.¹⁸⁶ In Europe and Asia, the ticks *I ricinus* and *I persulcatus* are the most common vectors.¹⁶⁹ Most cases of Lyme disease occur from May through August, corresponding



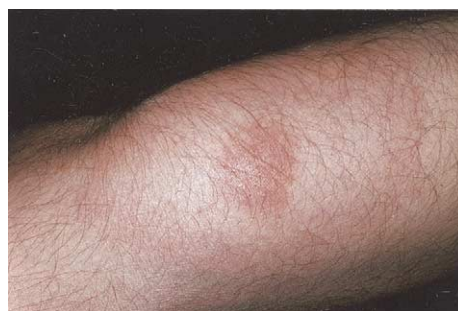

Fig 7. Erythema migrans, Lyme borreliosis. (Courtesy of Mark Lebwohl, MD.)

to peak nymphal-stage activity. The percentage of nymphal deer ticks carrying *Borrelia burgdorferi* may range from 15% to 85% in highly endemic areas.¹⁸⁷ The natural reservoirs for the spirochete in the wild include deer, sheep, bison, small rodents, and lizards.¹⁸⁸ Studies have shown that the longer a *B burgdorferi*-infected tick remains attached to its host, the greater the rate of transmission of the spirochete.¹⁸⁹ Therefore prompt removal of any feeding tick is wise.

The hallmark cutaneous manifestation of Lyme disease is erythema migrans (Fig 7).^{169,190-193} It is the most common early manifestation of Lyme borreliosis.¹⁹³ Classically, the rash is that of an erythematous, annular patch that expands centrifugally from the site of the tick bite, leaving a central clearing.¹⁶⁷ The rash of erythema migrans may extend over large areas of skin when fully developed, but smaller and atypical rashes occur frequently.¹⁵⁹ Commonly, the involved area is warmer than the surrounding normal-appearing skin.¹⁹³ With the possible exception of mild pruritus, the patch often goes unnoticed by the patient.¹⁹³

Borrelia burgdorferi spreads locally in the skin, eliciting interleukin-1 production by skin macrophages.¹⁹⁴ In addition to systemic flulike symptoms, hematologic spread of the spirochetes may trigger multiple annular erythematous patches, urticaria, and lichenoid exanthemas. The presence of multiple lesions of erythema migrans always indicates disseminated disease. The histopathologic appearance of a biopsy specimen taken from the center of an erythema migrans patch, with the exception of the presence of spirochetes, is no different from reactions caused by other arthropod bites, such as fleas and mosquitoes, in which one sees a perivascular infiltrate of lymphocytes, eosinophils, and histiocytes.^{191,195,196}

Erythema migrans may be present in only 50% of Lyme disease patients and, when present, may develop anytime from 4 days to 3 weeks after infec-

tion.^{167,169} In addition, not all cases of erythema migrans will be in the classical bull's-eye pattern. Variants include diffuse, speckled, homogeneous, and vesicular patches.¹⁹⁷ Erythema migrans can also be hemorrhagic or nonmigratory.¹⁶⁹ Erythema migrans may spontaneously regress within weeks or months but may also persist and spread. Patches remaining for 4 weeks or longer are referred to as erythema chronicum migrans. Other conditions, such as granuloma annulare, fixed drug eruptions, cellulitis, contact dermatitis, and dermatophytoses, may be confused with atypical erythema migrans.¹⁹² Therefore neither the presence nor the absence of this sign can be relied on for the diagnosis and institution of treatment.

Another cutaneous manifestation of Lyme borreliosis is borrelial lymphocytoma (lymphadenosis benigna cutis, lymphocytoma cutis).^{193,198-200} This illness usually presents as a solitary, 1- to 5-cm-diameter, bluish-red papule, plaque, or nodule. A lymphoreticular proliferation is seen within the dermis or subcutis; the epidermis is generally unaffected.¹⁹⁵ Lymphocytomas belong to the group of pseudolymphomas, which are benign lymphoreticular disorders that may simulate true lymphomas both clinically and histologically. Pseudolymphomas arise in response to antigenic stimulation, as can be seen in tattooing, vaccination, acupuncture, and *Borrelia burgdorferi* infection.¹⁹⁸ Most cases have been reported in central, eastern, and northern Europe and in immigrants from these regions.¹⁹⁸ In most patients with borrelial lymphocytoma, the borrelial lymphocytoma is the first and only cutaneous sign of Lyme disease.¹⁹⁹ The reaction may develop at the site of the tick bite or some distance away. The incubation period may be weeks to many months. Sites of predilection are the earlobe, areola, nose, and scrotum, probably reflecting the spirochete's preference for lower body temperature.^{193,198} Recent studies indicate the condition may be more common in children.¹⁹³ When *B burgdorferi* is suspected as the cause, a trial of penicillin or doxycycline may be worthwhile.

A late cutaneous manifestation of Lyme borreliosis is acrodermatitis chronica atrophicans.²⁰¹⁻²⁰⁴ This lesion is characterized by an initial inflammatory phase appearing as a bluish-red edematous erythema that, if left untreated, may lead to atrophy of all skin layers and usually occurs on the dorsal portion of the hand, elbow, foot, or knee.²⁰⁵ Acrodermatitis chronica atrophicans is seen in middle-aged and elderly European patients and in immigrants from Europe.²⁰² *Borrelia burgdorferi* has also been implicated in anetoderma and sclerotic skin

lesions, including morphea-like plaques and lichen sclerosis et atrophicus.^{206,207}

There may be differences in the manifestations of Lyme disease based on geographic region. In Japan, for instance, patients may follow a relatively milder course, with erythema chronicum migrans being the only manifestation of the disease in most patients.¹⁸¹ As mentioned previously, acrodermatitis chronica atrophicans, a late cutaneous manifestation of the disease, is seen almost exclusively in European patients.²⁰² It is possible that these variations may be due, at least in part, to regional differences in *Borrelia* species. Clearly, clinicians must keep the regional variations of Lyme disease and the travel history of patients in mind when diagnosing and treating the disease.

The diagnosis of Lyme borreliosis is critical, since early treatment can definitively eradicate the spirochete. Successful treatment of late infections is more difficult and, in some cases, futile. The results of enzyme-linked immunosorbent assays that detect antiborrelia antibody are commonly falsely negative, as reactive immunoglobulins may be bound up in immune complexes.¹⁶⁹ In addition, up to 6 weeks may pass before detectable quantities of antibody to the spirochete develop in a patient.²⁰⁸⁻²¹³ Until better laboratory tests are widely available, the diagnosis of Lyme disease should be based on compatible clinical findings in a patient with a reasonable risk for exposure to ticks in a Lyme-endemic area.^{159,169} Early Lyme disease responds readily to a variety of oral antibiotics (eg, amoxicillin, doxycycline, erythromycin), usually taken for 2 to 3 weeks.^{169,214-217} Lyme disease with neurologic involvement warrants treatment with an antibiotic, such as ceftriaxone, that penetrates the blood-brain barrier.^{159,169,218-223}

Prevention of bites is the most important measure in controlling both local and systemic tick-related diseases. Permethrin, when applied directly to clothing, may be the most effective tick repellent, given its long duration of action and actual ability to kill ticks.¹⁷⁰ DEET can be applied to exposed skin surfaces.¹⁶⁹ Vaccines have been developed for Lyme disease with the use of recombinant *B burgdorferi* lipidated outer surface protein as the antigen.¹⁸⁷ LYMERix (GlaxoSmithKline, Philadelphia, Pa) was licensed by the Food and Drug Administration in 1998 for use in patients aged 15 to 70 years old.²²⁴ However, the vaccine was removed from commercial use in the United States in 2002 owing to insufficient demand.²²⁵

CHILOPODA AND DIPLOPODA

Centipedes are distinguished from millipedes in that the former have one pair of legs per body

segment and the latter have two pairs per body segment.²²⁶ Centipedes are nocturnal carnivores that may produce painful bites. The *Scolopendra* species, found throughout the western United States, may attack when its habitat is disturbed.²²⁷ In addition to severe pain and erythema, localized sweating, edema, secondary infection, and ulceration may be seen.^{47,228} Treatment consists of analgesia, including opiates if necessary, and antihistamines.^{229,230}

Millipedes are generally harmless vegetarians that do not bite. However, when disturbed or threatened, they may emit a toxic substance from repugnatorial glands on either side of each segment.⁴⁷ This fluid may produce burning and blistering, but severe reactions are seen mainly in tropical species. The oily, viscous material causes a brownish discoloration of the skin that may persist for months.^{231,232} In one case, mahogany discoloration of a child's toes was misdiagnosed as gangrene.²³¹ Other cases have been mistaken for thermal injuries.²³³ Some millipedes are capable of spraying noxious secretions.²³⁴ This occurrence can result in various eye lesions, including periorbital discoloration, periorbital edema, conjunctivitis, or keratitis.²³⁵

INSECTS (INSECTA)

Insects that bite are the Anoplura (lice), Diptera (flies, mosquitoes), Hemiptera (bedbugs, kissing bugs), and Siphonaptera (fleas). Insects that sting are members of the order Hymenoptera (ants, bees, wasps).

Lice and psocoptera

Blood-sucking lice have long been successful obligate parasites of humans.^{47,236-241} Pediculosis can be divided into three conditions: pediculosis capitis (head lice), caused by *Pediculus humanus* var. *capitis*; pediculosis corporis (body lice), caused by *P. humanus* var. *corporis*; and phthiriasis pubis (pubic lice), caused by *Phthirus pubis*.^{162,242} Lice range from 1.5 to 4.5 mm in length, depending on the species, and the female may lay up to 300 eggs, or nits, in her 30-day life cycle. Lice pierce the skin every few hours to receive a blood meal but can live away from the host for about 2 days.¹⁶²

No age or economic stratum is immune to *Pediculus humanus capitis*, although crowded conditions are associated with a higher prevalence. *P. humanus capitis* is the most prevalent parasitic infection of children in the United States.²⁴³ African Americans are almost never affected, owing to the physical structure of their hair.¹⁶² In general, the only complaint is pruritus. The nits can easily be seen at the base of the hairs; careful inspection may reveal the adult louse.²⁸ Head lice can be transmitted by direct contact or via fomites such as combs, hats, and

bedding.^{47,244,245} Treatment is simple: a 1% permethrin cream rinse. The cream is lathered through the hair, left on for 10 minutes, and thoroughly rinsed out. A fine-tooth comb should be used to remove adherent nits. Permethrin-resistant *P. humanus capitis* lice have been identified in the United States.²⁴⁶ In cases of these lice, 0.5% malathion lotion has proven effective.²⁴⁶ Head lice can transfer to pillowcases, which pose a reinfection risk and should be cleaned as part of management.²⁴⁴

Unlike *P. humanus capitis*, the body louse, *P. humanus corporis*, has become less common in the general population.⁴⁷ It hides in the seams of clothing and is not usually on the skin except when it is taking a blood meal. Nits of the body louse adhere to fibers in the seams of clothing. Pruritus may be the only symptom of *P. humanus corporis* infestation in some patients. However, small red papules can be found under the arms and on the upper parts of the shoulders, the flank, and the neck in some cases. Chronic scratching may result in characteristic hemorrhagic puncta and linear excoriations found most often on the neck and upper portion of the shoulders. Maculae ceruleae, which appear as bluish brown hemosiderin-laden macules, can also be found with body louse infestation.²⁴⁷ Maculae ceruleae represent intradermal hemorrhage at sites where the lice have fed.²⁴⁷ The body louse serves as a vector for diseases such as epidemic typhus (*Rickettsia prowazekii*), trench fever (*Bartonella quintana*), and relapsing fever (*Borrelia recurrentis*).^{47,162,247} This role becomes especially troublesome during periods of war or natural disaster when sanitation is poor. Homeless people and refugees are also threatened by these diseases, as their living conditions, which may include overcrowding and poor sanitation, promote infestation by body lice. *Bartonella quintana* has reemerged as an important pathogen among homeless populations in cities in the United States and Europe.²⁴⁸ This pathogen, which is spread by *P. humanus corporis*, is capable of causing trench fever, endocarditis, and in immunocompromised hosts, chronic bacteremia, bacillary angiomatosis, and chronic lymphadenopathy.²⁴⁸ Treatment of body lice should be directed at eradication of lice from clothing and the home. Lice can be eliminated from clothing by laundering in hot water or drying at a high temperature.²⁴⁷

The crab or pubic louse, *Phthirus pubis*, is usually transmitted by sexual contact but may be transferred by clothing or infested hairs (Fig 8).¹⁶² Pubic lice are not limited to the pubic region and may be found on other short hairs of the body, such as body hair, eyebrows, and hair at the scalp line.⁴⁷ When they are

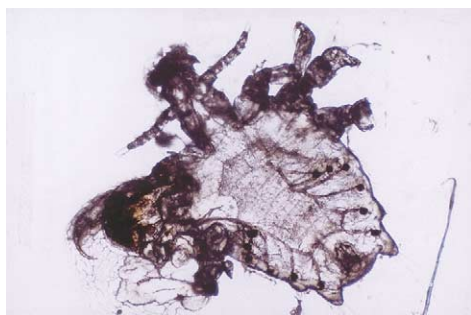

Fig 8. The crab or pubic louse, *Phthirus pubis*.

found on the eyelashes, the condition is termed *pediculosis ciliaris*.²⁴⁹ Thirty days may elapse before pruritus begins. As with body louse infestation, pubic louse infestation can also cause maculae ceruleae.²⁴⁷ Treatment is the same as that for pediculosis capitis, with the exception that pediculosis of the eyelashes should be treated with an occlusive ophthalmic ointment applied to the eyelid margins for 10 days.²⁴⁹ Sexual contacts should be informed and undergo treatment as well.

Psocoptera are licelike insects that are ubiquitous in the environment. These insects feed on decaying matter, tree bark, stored grain, and even mildewed books, which has garnered them the name "book lice."²⁵⁰ Human infestation by psocoptera can occur and is usually associated with an infestation of a pet habitat or a library.²⁵⁰ Diagnosis may be achieved by means of microscopic examination of the louse. Treatment is directed at eliminating the environmental source of the psocoptera.²⁵⁰

Flies and mosquitoes

The order Diptera consists of the two-winged, or true, flies, and collectively, its members are responsible for the transmission of more diseases worldwide than any other arthropod order.^{47,251} Malaria is transmitted by the *Anopheles* mosquito, while yellow and dengue fever are spread by the *Aedes* mosquito. *Culex* species transmit filarial diseases, as well as encephalitis viruses.²⁵² In the continental United States, female *Aedes* mosquitoes are responsible for most bites. Males are harmless, since they do not possess piercing mouthparts.

Pruritic wheals and papular lesions form in response to irritating salivary secretions that are injected to anticoagulate the blood. Depending on the sensitivity of the victim, mosquito bites may have an urticarial, vesicular, eczematoid, or granulomatous appearance.^{47,253-257} Scents and bright colors, which are attractants for mosquitoes, are best avoided on warm summer nights.²⁵⁸ The most effective repellent for all biting flies, including mosquitoes, is diethyl-

toluamide. In general, a product containing 10% to 30% diethyltoluamide is adequate protection for most outdoor activities.¹⁷⁰ For camping and other prolonged activities in wooded areas, long-acting diethyltoluamide formulations or traditional preparations that contain 40% to 50% diethyltoluamide are recommended.¹⁷⁰ Diethyltoluamide concentrations of less than 7% should be used on children.¹⁸⁶ Studies have shown the ability of the antihistamines cetirizine and ebastine, administered prophylactically as a single 10-mg dose, to decrease wheal formation and subsequent pruritus from mosquito bites.^{254,258}

Mosquitoes are responsible for the recent outbreaks of West Nile virus in the United States. The first time West Nile virus was detected in the western hemisphere was during an outbreak of meningoencephalitis in the New York City area during 1999 that resulted in 7 deaths.²⁵⁹ By 2002, West Nile virus had caused the largest arboviral meningoencephalitis outbreak ever recorded in North America.²⁶⁰ West Nile virus is widely distributed in Africa, Asia, Europe, and Australia.^{261,262} *Culex* mosquitoes serve as the principal maintenance and amplifying vectors of West Nile virus, which is maintained in a bird-mosquito-bird cycle, while *Aedes* and *Ochlerotatus* mosquitoes may also be bridging vectors, capable of spreading the virus to humans.²⁶⁰⁻²⁶³ Because of similarities in hosts between West Nile virus and St. Louis encephalitis, and the wide distribution of St. Louis encephalitis in the western hemisphere, it is likely that West Nile virus will spread widely throughout North and South America.^{260,261}

West Nile fever develops in approximately 20% of infected humans.²⁶⁴ Other than the flulike illness seen with West Nile fever, an erythematous macular, papular, or morbilliform eruption affects the neck, trunk, and extremities of 20% of patients.^{259,265} Fortunately, severe neurologic manifestations of West Nile fever, including meningitis and encephalitis, are rare. Advanced age is the most important risk factor for a fatal outcome with the disease.²⁶⁰ Therapy for West Nile fever is generally supportive.

Other biting flies include midges, horse flies, deer flies, and black flies.^{47,266,267} Black flies of the family Simuliidae are vectors for onchocerciasis (African river blindness) and tularemia.²⁶⁸ Cutaneous myiasis may be caused by the deposition of fly larvae into open wounds.²⁶⁹⁻²⁷³ Other important flies worldwide are the sand fly (*Phlebotomus*), which is a vector for leishmanial parasites, and the tsetse fly (*Glossina*), which is a vector for trypanosomes that cause sleeping sickness.^{50,252,274-277}

Diptera bites should be cleansed thoroughly with soap and water to avoid secondary infection. A short

course of topical steroids and systemic antihistamines may be used to control pruritus. Rare allergic reactions should be treated aggressively.

Bees, wasps, and ants

The order Hymenoptera includes bees, wasps, and ants.^{47,278} Many have evolved poison glands, used by some for defense and by others for overcoming prey.²⁴⁸ Hymenoptera stings are an important problem because of their high incidence and ability to produce fatal anaphylactic reactions.²⁷⁹⁻²⁹⁷ Stings produce immediate burning and pain, followed by an intense, local, erythematous wheal. This "normal" reaction to hymenopteran stings usually subsides within several hours. However, more extensive local reactions can occur, such as swelling at the sting site greater than 6 inches in diameter and induration lasting as long as 7 days.^{296,298} These large local reactions may be due to venom-specific IgE antibodies formed in sensitized persons. A cell-mediated immune response has also been implicated in these reactions.²⁹⁶ Cool compresses, shake lotions (such as those containing calamine), mild analgesics, and oral antihistamines can be used to control pain and edema. Systemic steroids, such as prednisone, may be effective in cases of extensive, disabling local edema.²⁹⁸

Generalized systemic reactions to hymenopteran stings occur in 0.4% to 3% of patients. Anaphylaxis occurs in male victims about twice as often as in female victims, but this finding probably represents a difference in exposure rate rather than a true sex predilection.^{281,298} Anaphylactic reactions to insect stings are not different from anaphylaxis due to other causes, and include generalized urticaria, angioedema, and bronchospasm.^{47,285,287,288} Treatment for anaphylaxis includes subcutaneous epinephrine hydrochloride (0.5 mL of 1:1000 dilution) administered as soon as possible.²⁹⁸ Oral or parenteral diphenhydramine may be added to control urticaria and pruritus. Oxygen may be necessary for laryngeal edema that leads to respiratory compromise. Acute anaphylaxis subsides within 20 minutes in most cases; when symptoms persist, systemic steroids should be given. Other than prior reaction, no clinical criteria exist to accurately predict those at risk for anaphylaxis from stings.^{280,283} Intradermal skin puncture tests can be performed with very dilute quantities of venom.²⁹⁶ Positive skin reactions will identify those patients with circulating, venom-specific IgE. People known to be at risk for hymenopteran anaphylaxis may undergo venom immunotherapy, which has been shown to be an effective prophylactic technique.²⁸² These individuals should

always carry a preloaded epinephrine-filled syringe for emergency self-administration.

In any case of bee sting, one should carefully remove the stinger, if it is present. One should avoid using his or her fingers or tweezers, as they may squeeze additional venom into the victim. Ideally, the blade of a butter knife, or even a credit card, should be used to remove the stinger. The honeybee leaves a barbed ovipositor and paired venom sacs impaled in the victim. Attached musculature will continue to pump venom if the sac is not removed.²⁹⁹ A honeybee dies after stinging, since it eviscerates itself by depositing its venom sac. Bumblebees and wasps do not have barbed stingers and therefore may sting repeatedly.⁴⁷

Imported fire ants (*Solenopsis invicta*), originally from Brazil, are well established in the southeastern United States.³⁰⁰⁻³¹⁷ They were first noted in the port city of Mobile, Alabama, in the 1930s, having apparently been stowaways on a shipment of nursery stock and sod.³⁰⁷ The ants now occupy more than 310 million acres in 12 states.³¹⁸ Because they attack in groups, they are particularly vicious. Should their anthill be disturbed, they will swarm and sting any passerby with the venomous apparatus at the base of their abdomens.³¹⁹ The stings begin as an intense inflammatory, wheal-and-flare reaction, which becomes a sterile pustule.^{47,320} The epidermis covering the pustule sloughs off over a period of 48 to 72 hours.³²¹ Localized necrosis and scarring may result.³¹⁹ Sensitized persons may develop striking bulbous reactions (Fig 9). The pustules tend to form in the shape of a ring, since the ants bite the flesh and then pivot and sting in a circular pattern.⁴⁷ Because of their tendency to swarm, and the fact that each ant may sting multiple times, up to 3,000 stings on one person are not uncommon.³¹⁹ There are also reports of attacks that occur indoors against residents of health care facilities.³²² Studies have shown, on the basis of allergic-specific IgE, that imported fire ants may be the arthropod posing the greatest risk for anaphylaxis to adults who live in endemic areas.³²³ Conventional and rush immunotherapy performed with imported fire ant whole-body extract have proved effective and safe for the treatment of imported fire ant hypersensitivity.³²⁴

Bedbugs

Most hemiptera (or true bugs) feed on plants. Only the Cimicidae family, which includes bedbugs (*Cimex lectularius*), and the Reduviidae family, which includes kissing bugs (*Triatoma* species), commonly feed on humans.⁴⁷

The common bedbug (*Cimex lectularius*), like its cousins, the Anoplura, or lice, has for centuries been



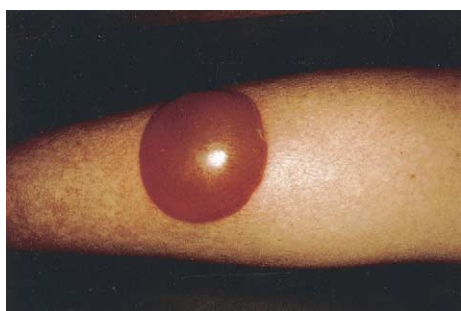

Fig 9. Bullous reaction to fire ant bite on arm. (Courtesy of Mark Lebwohl, MD.)

the source of much grief for mankind. Although economic progress and improved sanitation in developed countries have led to a steady decline in recent years, bedbugs continue to be a problem in tropical and subtropical regions of developing countries. The bedbug characteristically is very flat dorsoventrally and has an oval, broad body. The insect is 3 to 6 mm in length and wingless and, although incapable of flight or jumping, can run rapidly with its six legs when ambient temperatures are sufficiently warm.³²⁵⁻³²⁷

The bedbug is a nocturnal feeder, coming out of hiding when its victim has retired to bed. When not feeding, it stays hidden in the cracks and crevices of headboards and furniture, behind loose wallpaper, in picture frames, or any dark place that can accommodate its flattened body.³²⁷ Bedbugs are spread chiefly in clothing and baggage of travelers and visitors, secondhand beds, and laundry.^{28,325} The bites are painless, and these bloodsuckers are not usually noticed unless large numbers are present.⁴⁷ Unlike head and pubic lice, the bedbug does not remain on the body after feeding. After the 4 to 12 minutes necessary to complete a meal, the bedbug will return to its place of hiding.³²⁷ Bites are usually multiple and may be arranged in an irregular, linear fashion. Bites that occur in a row of three are sometimes referred to as "breakfast, lunch, and dinner."³²⁸ Reactions to the bites consist of wheals and papules,²⁹ with a small hemorrhagic punctum at the center.³²⁷ Blood that oozes from the wounds may be seen as flecks on the bedsheets.⁵⁰ As already mentioned, sensitized persons may develop papular urticaria in response to bedbug bites (Fig 10). Bullous reactions are not uncommon.³²⁷ Minimal symptomatic treatment and good hygiene to prevent pruritus and secondary infection are sufficient in most cases.³²⁹ In the presence of a secondary infection, topical antiseptic lotion or antibiotic cream should be applied.³³⁰

Along with the roles of other blood-sucking arthropods in the transmission of infectious dis-

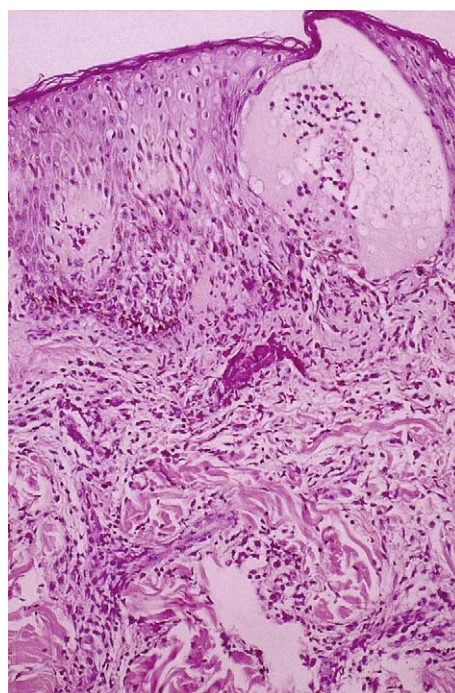

Fig 10. Center of arthropod bite shows subepidermal vesiculation, eosinophils between collagen bundles and perivascular eosinophils, and edema of the papillary dermis. Retained mouthparts are present. (Hematoxylin-eosin stain; original magnification $\times 100$. Courtesy of W. Clark Lambert, MD, PhD.)

ease, that of the bedbug has gained increasing interest in recent years. Laboratory studies have shown that the bedbug is a good incubator for *Leishmania donovani*, *Leishmania tropica*, and *Rickettsia burnetii*, the causative agent of epidemic typhus. There is currently no convincing evidence that *Cimex* species act as vectors in the natural state; however, studies that show transmission of the hepatitis B virus from infected bedbugs to laboratory rabbits and guinea pigs raise the possibility of such transmission to human beings in endemic areas.^{325,326,331,332}

Reduviid bugs

The kissing or assassin bugs (*Triatoma* species) belong to the family Reduviidae of the order Hemiptera, or "true bugs."²⁴⁸ Reduviidae are distinguished by a triangular shape on their backs, just behind the head, formed by the meeting of the membranous wings.²⁴⁸ All are bloodsuckers and possess piercing mouthparts, complete with four pairs of stylets, to penetrate the skin of their victims.³³² Most of the 4,000 species of Reduviidae are found in the Americas, with a few species in Africa, Asia, and Europe.⁴⁷ Reduviidae are medically important because they spread *Trypanosoma cruzi*, the

causative agent of Chagas disease, which affects 15 to 20 million people in South and Central America. Kissing bugs earned their name for their predilection to bite on or near the lips.³³³⁻³³⁹ Using their specialized probosci, kissing bugs take a blood meal, then characteristically turn around and defecate immediately after feeding. The trypanosomes are inoculated when the victim subsequently scratches the infected feces into the wound.⁴⁷ Within South and Central America, *T cruzi* is the leading cause of heart disease, accounting for one-quarter of all deaths in the 25- to 44-year age group.³³³ *T cruzi* can also involve the esophagus, colon, and nervous system.³⁴⁰

Kissing bugs are found in the southwest United States, especially from Texas to California.³³⁷ These large (3-cm diameter) winged insects are brown to black, with small stripes of red or orange in some species.³³⁴ The bites of these nocturnal insects occur almost exclusively in rural areas, where the reduviid can find refuge in animal burrows and in the cracked walls of poorly constructed buildings.³³³ Kissing bugs usually prey on rodents, but during periodic flights, they move toward the lights of desert homes.³¹⁹ The painless bite occurs only while the host is sleeping, since the blood meal takes ten or more minutes to complete.³³⁴ Bites have been associated with papular, urticarial, and bullous reactions^{319,334,335}; hemorrhagic wounds that resemble bites of the brown recluse spider have also been reported.^{307,339} A small proportion of those bitten may develop generalized, acute allergic reactions. In these instances, the victim awakens with the sudden onset of anaphylactic signs and symptoms.³³⁶⁻³³⁹

Fleas

Fleas are exclusive bloodsuckers belonging to the insect order Siphonaptera.²⁵ They are small (about 3 mm long), wingless, and capable of jumping to a height of 7 inches.⁴⁷ Certain species, most notably the rat fleas (*Xenopsylla cheopis* and *X braziliensis*), transmit bubonic plague and typhus.^{47,341-343} Other species are also capable of transmitting disease. A tropical species called *Tunga penetrans* (sand flea) is the etiologic agent of tungiasis, an infestation caused by penetration of the adult flea into the skin of human feet, usually in the web spaces, leading to pain, pruritus, bacterial infection, and sometimes, autoamputation of toes.^{15,344} During the feeding process, a flea's specialized mouthparts pierce the host's skin to siphon blood, while saliva is secreted to prevent coagulation. Flea saliva is highly antigenic, capable of producing a pruritic, papular rash.^{26,345} As mentioned previously, fleas are one of the most common causes of papular urticaria. Fleas must be eradicated from the environment to effectively elim-

inate the problem of bites. Topical corticosteroids and antipruritics, along with oral antihistamines, should be used to decrease the intense pruritus and to lessen the chance of secondary infection due to scratching.

OTHER ARTHROPODS

Moths and butterflies

The Lepidoptera order is medically important because of the irritant and allergenic properties of the hairs (setae) of caterpillars, moths, and butterflies.^{47,346-350} In the spring of 1981, the northeastern part of the United States had a massive infestation of the gypsy moth caterpillar, *Lymantria dispar*. Thousands of patients with an unusual pruritic dermatitis presented with stinging, pruritic, erythematous papules often arranged in linear streaks.³⁴⁹ Dyspnea and respiratory difficulties were also reported.³⁴⁹ The cutaneous reactions were distributed on both covered and uncovered areas, especially on the upper and lower extremities. Almost all cases resolved within a few days to 2 weeks.^{347,349}

An estimated 50 to 150 species within the Lepidoptera order are thought to produce lepidopterism, which describes the aggregate of medical effects caused by caterpillars, moths, and butterflies.³⁴⁶ Theories regarding the pathophysiology of lepidopterism include mechanical irritation by pointed setae, cell-mediated hypersensitivity to the setae, and toxin injection through hollow setae.^{346,348} No single hypothesis adequately explains the variety of reactions observed; in all likelihood, lepidopterism is caused by a combination of the aforementioned mechanisms. Warm spring weather is associated with an increase in the incidence of this dermatitis, as outdoor activities lead to contact with the free, wind-blown setae. House pets may possibly contribute to the incidence of lepidopterism by transporting the allergenic setae on their fur into the home or workplace.³⁴⁶

Treatment of the acute disease is largely symptomatic. Systemic antihistamines and topical preparations that contain menthol and camphor can be used to control pruritus. Moderate- to high-potency topical steroids may help alleviate itching in some cases, and systemic steroids should be reserved for severe reactions.^{346,348} Setae can be removed from the skin by "stripping" with adhesive tape.³⁴⁸

Whereas pruritus is characteristic of caterpillar dermatitis, the hallmark of the sting of the asp or puss caterpillar (*Megalopyge opercularis*) is intense pain out of proportion to the size of the lesion produced.^{47,319,351-353} A characteristic train-track pattern of purpura often appears at the site of the sting.³⁵² This caterpillar possesses hairs that pene-

trate the skin and inject venom, not unlike a hypodermic syringe.³¹⁹ The range of the puss caterpillar is from Maryland down the eastern seaboard to Florida and across the states bordering the Gulf of Mexico. Texas is considered to harbor the largest population of this caterpillar.^{346,350} Intractable pain caused by the sting of the puss caterpillar may require oral or parenteral narcotic analgesics.^{346,351-353}

Beetles

Since there are more than 250,000 species of beetles, Coleoptera is the largest order in the animal kingdom.⁴⁷ Blister beetle dermatosis is a distinctive, seasonal vesiculobullous skin disorder produced by more than 200 species of beetles distributed worldwide.³⁵⁴⁻³⁶¹ The Spanish fly, *Lytta vesicatoria*, is the most famous of the blister beetles and is found in southern Europe.^{47,354} Several other blister beetle species are found in the central and southeastern areas of the United States.⁸ Although these beetles neither bite nor sting, tense vesicles or bullae are produced when cantharidin, a chemical product of the beetles, is rubbed onto the skin after the insects are crushed.^{47,362-364} Cantharidin is sometimes used in the treatment of common warts and molluscum contagiosum. Affected areas should be washed with soap and water, and bandaged until the blisters resolve.⁸

Several species of carpet beetles are found in the United States, the most common being the black carpet beetle, *Attagenus megatoma*,⁴⁵ and the common carpet beetle, *Anthrenus scrophulariae*.³⁶⁵ Allergic papulovesicular dermatitis arises in response to the larvae of the beetles but not to the beetle itself.⁴⁷ Larvae of these species feed on wool, hide, and other organic materials.^{45,223,322}

REFERENCES

- Carbonaro PA, Janniger CK, Schwartz RA. Spider bite reactions. *Cutis* 1995;56:256-9.
- Carbonaro PA, Janniger CK, Schwartz RA. Scorpion sting reactions. *Cutis* 1996;57:139-41.
- Wikel SK. Immune responses to arthropods and their products. *Ann Rev Entomol* 1982;27:21-48.
- Yates AB, Moffitt JE, de Shazo RD. Anaphylaxis to arthropod bites and stings: consensus and controversy. *Immunol Allergy Clin North Am* 2001;21:635-51.
- Stibich A, Schwartz RA. Papular urticaria. *Cutis* 2001;68:89-91.
- Bowen R. Insects and allergic problems. *South Med J* 1951;44:836-41.
- Gordon H. Observations on lichen urticatus. *Lancet* 1933;225:126-8.
- Goddard J. Physician's guide to arthropods of medical importance. New York: CRC Press; 1996.
- Bateman T. A practical synopsis of cutaneous disease. London: Longman, Hirst, Rees, Orme and Brown; 1813.
- Fitzpatrick TB, Johnson RA, Wolff K, Suurmond D. Color atlas and synopsis of clinical dermatology: common and serious diseases. New York: McGraw-Hill; 2001.
- McKiel JA, West AS. Nature and causation of insect bite reactions. *Pediatr Clin North Am* 1961;8:795-814.
- Stibich AS, Schwartz RA. Papular urticaria. eMedicine Dermatol [serial online] 2003;4(6). Available at: <http://author.emedicine.com/derm/topic911.htm>. Accessed Aug 15, 2003.
- Sherman BV, Monroe EW. Urticaria and angioedema. In: Stone J, editor. Dermatologic immunology and allergy. St. Louis: Mosby; 1985. p. 333-51.
- Demain JG. Papular urticaria and things that bite in the night. *Curr Allergy Asthma Rep* 2003;3:291-303.
- Sunenshine PJ, Janniger CK, Schwartz RA. Tungiasis. In: Demis DJ, editor. Clinical dermatology. Philadelphia: Lippincott; 1999. Unit 18-33. p. 1-10.
- Schaffer B, Jacobsen C, Beerman H. Histopathologic correlation of lesions of papular urticaria and positive skin test reactions to insect antigens. *Arch Dermatol Syphilol* 1954;70:437-42.
- Walzer A, Grolnick M. The relation of papular urticaria and prurigo mitis to allergy. *J Allergy* 1934;5:240-56.
- Rook A. Papular urticaria. *Pediatr Clin North Am* 1961;8:817-33.
- Rook A, Frain-Bell W. Papular urticaria. *Arch Dis Child* 1953;28:304-10.
- Goldman L. Lichen urticatus syndrome as a manifestation of sensitivity to bites from various species of arthropods. *Arch Dermatol Syphilol* 1948;58:74-9.
- Shaffer B, Jacobson C, Pori P. Papular urticaria: its relationship to insect allergy. *Ann Allergy* 1952;10:411-21.
- Mathews KP. Urticaria and angioedema. *J Allergy Clin Immunol* 1983;72:1-14.
- Bolam RM, Burt ET. Flea infestation as a cause of papular urticaria: a preliminary investigation. *Br Med J* 1956;1:1130-3.
- Lunsford CJ. Flea problem in California. *Arch Dermatol Syphilol* 1949;60:1184-202.
- Medleau L, Miller WH Jr. Flea infestation and its control. *Int J Dermatol* 1983;22:378-9.
- Hutchins ME, Burnett JW. Fleas. *Cutis* 1993;51:241-3.
- Shaffer B, Spencer MC, Blank H. Papular urticaria: its response to treatment with DDT and the role of insect bites in its etiology. *J Invest Dermatol* 1948;2:293-8.
- Allington HV, Allington RR. Insect bites. *JAMA* 1954;155:240-7.
- Sansom JE, Reynolds NJ, Peachey RDG. Delayed reaction to bed bug bites. *Arch Dermatol* 1992;128:272-3.
- Elder D, Elenitsas R, Toffrede M, Johnson B Jr, Miller JJ, Miller OF III. Synopsis and atlas of Lever's histopathology of the skin. Philadelphia: Lippincott; 1999.
- Mellanby K. Man's reaction to mosquito bites. *Nature* 1946;158:554.
- Benaïm-Pinto C, Fassrainer A. Intradermal immunotherapy in children with severe skin inflammatory reactions to *Aedes aegypti* and *Culex quinque fasciatus* mosquito bites. *Int J Dermatol* 1990;29:600-1.
- Selim MM, Dvorak R, Khalifa T, al-Awadi I, al-Humaidi A, al-Faris M. Insect bite lesions in Kuwait possibly due to *Leptodermus minutus*. *Int J Dermatol* 1990;29:507-10.
- Goldman L, Rockwell E, Richfield DF. Histopathological studies on cutaneous reactions to the bites of various arthropods. *Am J Trop Med Hyg* 1952;1:514-25.
- Rockwell EM, Johnson P. The insect bite reaction. *J Invest Dermatol* 1952;19:137-55.
- Gordon RM. Reactions produced by arthropods directly injurious to the skin of man. *Br Med J* 1950;2:316-8.
- Katzenellenbogen I. Acrodermatitis urticarioides. *Arch Dermatol Syphilol* 1947;55:621-9.
- Parkhurst HJ. Trombidiosis (infestation with chiggers). *Arch Dermatol Syphilol* 1937;35:1011-36.

39. Ackerman AB, Bennin B. Histologic diagnosis of inflammatory skin diseases: an algorithmic method based on pattern analysis. Philadelphia: Lippincott; 1997.
40. Caputo R, Gelmetti C. Pediatric dermatology and dermatopathology: a concise atlas. London: Martin Dunitz; 2002.
41. Jordaan HF, Schneider JW. Papular urticaria: a histopathological study of 30 patients. *Am J Dermatopathol* 1997;19:119-26.
42. Shelley WB, Shelley ED. Delusions of parasitosis associated with coronary bypass surgery. *Br J Dermatol* 1988;118:309-10.
43. Wiltz H Jr, Lambert WC. Delusions of parasitosis. *Ariz Med* 1984; 41:379-82.
44. Pillsbury DM, Sternberg TH. Lichen urticatus (papular urticaria): treatment with parathyroid extract; theoretical consideration of the etiology. *Am J Dis Child* 1937;53:1209-19.
45. Ahmed AR, Moy R, Barr AR, Price Z. Carpet beetle dermatitis. *J Am Acad Dermatol* 1981;5:428-32.
46. Millikan LE. Papular urticaria. *Semin Dermatol* 1993;12:53-6.
47. Scharf MJ, Daly JS. Bites and stings of terrestrial and aquatic life. In: Freedberg IM, Eisen AZ, Wolff K, Austen KF, Goldsmith LA, Katz SI, editors. *Fitzpatrick's dermatology in general medicine*. New York: McGraw-Hill; 2003. p. 2261-98.
48. Long D, Snetsinger R, Helm KF. Localized pruritic rash due to recurrent spider bites. *J Geriatr Dermatol* 1995;3:186-90.
49. Levi HW, Levi LR. A guide to spiders and their kin. New York: Golden; 1968.
50. Horsfall WR. Diseases caused by arthropods. In: Horsfall WR, editor. *Medical entomology, arthropods and human Disease*. New York: Ronald; 1962. p. 173-203.
51. Stibich AS, Carbonaro PA, Schwartz RA. Insect bite reactions: an update. *Dermatology (Basel)* 2001;202:193-7.
52. Rees RS, Fields JP, King LE Jr. Do brown recluse spider bites induce pyoderma gangrenosum? *South Med J* 1985;78:283-7.
53. Stibich AS, Schwartz RA. Brown recluse spider bites. *eMedicine J* 2004;5(2). Available at: <http://author.emedicine.com/derm/topic598.htm>. Accessed: Aug 18, 2003.
54. Majeski JA, Durst CG. Necrotic arachnidism. *South Med J* 1976; 69:887-91.
55. Wasserman GS. Wound care of spider and snake envenomation. *Ann Emerg Med* 1988;17:1331-5.
56. Atkins JA, Wingo CW, Sodeman WA. Probable cause of necrotic spider bite in the Midwest. *Science* 1957;126:73.
57. Nance WE. Hemolytic anemia in necrotic arachnidism. *Am J Med* 1961;31:801-7.
58. Carbonaro PA, Schwartz RA. Recluse spider bites: a review of reactions and treatments. *Chronica Dermatol (Roma)* 1996;6: 845-52.
59. Murray LM, Seger DL. Hemolytic anemia following a presumptive brown recluse spider bite. *J Toxicol Clin Toxicol* 1994;32: 451-6.
60. Vorse H, Seccareccio P, Woodruff K, Humphrey GB. Disseminated intravascular coagulopathy following fatal brown recluse spider bite (necrotic arachnidism). *J Pediatr* 1972;80:1035-7.
61. Rees RS, Altenbern DP, Lynch JB, King LE Jr. Brown recluse spider bites: a comparison of early surgical excision vs dapsone and delayed surgical excision. *Ann Surg* 1985;202:659-63.
62. King LE Jr, Rees RS. Treatment of brown recluse spider bites. *J Am Acad Dermatol* 1986;14:691-2.
63. Svendsen FJ. Treatment of clinically diagnosed brown recluse spider bites with hyperbaric oxygen: a clinical observation. *J Arkansas Med Soc* 1986;83:199-204.
64. Osborn DC. Treatment of spider bites by high voltage direct current. *J Okla State Med Assoc* 1991;84:257-60.
65. King LE Jr. Spider bites. *Arch Dermatol* 1987;123:41-3.
66. Horen WP. Arachnidism in the United States. *JAMA* 1963;185: 839-43.
67. Pucevich MC, Chesney TMCC. Histopathologic analysis of human bites by the brown recluse spider. *Arch Dermatol* 1983; 119:851.
68. Berger RS. The unremarkable brown recluse spider bite. *JAMA* 1973;225:1109-11.
69. Elston DM, Eggers JS, Schmidt WE, Storrow AB, Doe RH, McGlasson D, et al. Histological findings after brown recluse spider envenomation. *Am J Dermatopathol* 2000;22:242-6.
70. Sams HH, Dunnick CA, Smith ML, King LE Jr. Necrotic arachnidism. *J Am Acad Dermatol* 2001;44:561-73.
71. Yiannias JA, Winkelmann RK. Persistent painful plaque due to a brown recluse spider bite. *Cutis* 1992;50:273-5.
72. Wilson DC, King LE Jr. Spiders and spider bites. *Dermatol Clin* 1990;8:277-86.
73. Masters EJ, King LE Jr. Differentiating loxoscelism from Lyme disease. *Emerg Med* 1994;26:47-9.
74. Osterhoudt KC, Zaoutis T, Zorc JJ. Lyme disease masquerading as brown recluse spider bite. *Ann Emerg Med* 2002;39:558-61.
75. Vetter RS, Bush SP. Chemical burn misdiagnosed as brown recluse spider bite. *Am J Emerg Med* 2002;20:68-9.
76. Roche KJ, Chang MW, Lazarus H. Cutaneous anthrax infection. *N Engl J Med* 2001;345:1611.
77. Gomez HF, Krywko DM, Stoecker WV. A new assay for the detection of *Loxosceles* species (brown recluse) spider venom. *Ann Emerg Med* 2002;39:469-74.
78. Isbister GK, Graudins A, White J, Warrell D. Antivenom treatment in arachnidism. *J Toxicol Clin Toxicol* 2003;41:291-300.
79. Centers for Disease Control. Necrotic arachnidism—Pacific Northwest, 1988-1996. *MMWR Morb Mortal Wkly Rep* 1996;45: 433-6.
80. Wasserman GS, Anderson PC. Loxoscelism and necrotic arachnidism. *J Toxicol Clin Toxicol* 1983;21:451-72.
81. Vest DK. Protracted reactions following probable hobo spider (*Tegenaria agrestis*) envenomation [abstract]. *Am Arachnol* 1993;48:10.
82. Exline H. New and little known species of *Tegenaria* (Araneida, Agelenidae). *Psyche* 1936;43:21.
83. Gertsch WJ, Ennik F. The spider genus *Loxosceles* in North America, and the West Indies (Araneae, Loxoscelidae). *Bull Am Museum Natural History* 1983;175:264-360.
84. Sadler MA, Force RW, Solbrig RM, Sommer S. Suspected *Tegenaria agrestis* envenomation. *Ann Pharmacother* 2001;35: 1490-1.
85. Akre RD, Catts EP. Spiders (WSU report number EB 1548). Pullman (WA): Washington State University Cooperative Extension; 1990.
86. Stibich AS, Schwartz RA. Black widow spider bites. *eMedicine J* 2004;5(2). Available at: <http://author.emedicine.com/derm/topic599.htm>. Accessed: Aug 18, 2003.
87. Burnett JW, Calton GJ, Morgan RJ. Latrodectism: black widow spider bites. *Cutis* 1985;36:121.
88. Wong RC, Hughes SE, Voorhees JJ. Spider bites. *Arch Dermatol* 1987;123:98-104.
89. Elston DM. What's eating you? *Latrodectus mactans*. *Cutis* 2002;69:257-8.
90. Clark RF, Wethern-Kestner S, Vance MV, Gerkin R. Clinical presentation and treatment of black widow spider envenomation: a review of 163 cases. *Ann Emerg Med* 1992;21:782-7.
91. Stahnke HL. Arizona's lethal scorpion. *Arizona Med* 1972;29: 490-3.
92. Minton SA. Venom diseases. Springfield (IL): Charles C Thomas; 1974.
93. Lucas SM, Meier J. Biology and distribution of scorpions of medical importance. In: Meier J, White J, editors. *Handbook of clinical toxicology of animal venoms and poisons*. New York: CRC; 1995. p. 205-19.

94. Ismail M, Abd-El Salam MA, Morad AM. Do changes in body temperature following envenomation by the scorpion *Leiurus quinquestriatus* influence the course of toxicity? *Toxicon* 1990; 28:1265-84.
95. Amitai Y, Mines Y, Aker M, Goitein K. Scorpion sting in children: a review of 51 cases. *Clin Pediatr* 1985;24:136-40.
96. Gateau T, Bloom M, Clark R. Response to specific *Centruroides sculpturatus* antivenom in 151 cases of scorpion stings. *J Toxicol Clin Toxicol* 1994;32:165-71.
97. Warrel DA. Venomous bites and stings in the tropical world. *Med J Australia* 1993;159:773-9.
98. Curry SC, Vance MV, Ryan PJ, Kunkel DB, Northey WT. Envenomation by the scorpion *Centruroides sculpturatus*. *J Toxicol Clin Toxicol* 1983;21:417-49.
99. Berg RA, Tarantino MD. Envenomation by the scorpion *Centruroides exilicauda* (*C. sculpturatus*): severe and unusual manifestations. *Pediatrics* 1991;87:930.
100. Bond GR. Antivenin administration for centruroides scorpion sting: risks and benefits. *Ann Emerg Med* 1992;21:788-91.
101. Lath GK, Bhattacherjee AK. Hemiplegia following scorpion sting. *J Indian Med Assoc* 1969;53:148-9.
102. Devi CS, Reddy CN, Devi SL, Subrahmanyam YR, Bhatt HV, Suvanakumari G, et al. Defibrination syndrome due to scorpion venom poisoning. *Br Med J* 1970;1:345-7.
103. Rimsza ME, Zimmerman DR, Bergeson PS. Scorpion envenomation. *Pediatrics* 1980;66:298-302.
104. Elston DM, Stockwell S. What's eating you? *Centruroides exilicauda*. *Cutis* 2002;69:16, 20.
105. Amitai Y. Clinical manifestations and management of scorpion envenomation. *Pub Health Rev* 1998;26:257-63.
106. LoVecchio F, Welch S, Klemens J, Curry SC, Thomas R. Incidence of immediate and delayed hypersensitivity to *Centruroides* antivenom. *Ann Emerg Med* 1999;34:615-9.
107. Blankenship ML. Mite dermatitis other than scabies. *Dermatol Clin* 1990;8:265-75.
108. Jackson R. Eczemas due to mites and microorganisms. *Canad Med Assoc J* 1977;116:156-61.
109. Krinsky WL. Dermatoses associated with the bites of mites and ticks (arthropoda: acari). *Int J Dermatol* 1983;22:75-91.
110. Ayres S Jr, Ayres S III. Demodectic eruptions (demodicosis) in the human. *Arch Dermatol* 1961;83:816-27.
111. Akilov OE, Mumcuoglu KY. Association between human demodicosis and HLA class I. *Clin Exp Dermatol* 2003;28:70-3.
112. Erbagci Z, Ozgoztasi O. The significance of *Demodex folliculorum* density in rosacea. *Int J Dermatol* 1998;37:421-5.
113. Arlian L, Morgan MS. Biology, ecology, and prevalence of dust mites. *Immunol Allergy Clin North Am* 2003;23:443-68.
114. Fine RM, Scott HG. Straw itch mite dermatitis caused by *Pyemotes ventricosus*: comparative aspects. *South Med J* 1965;58: 416-20.
115. Betz TG, Davis BL, Fournier PV, Rawlings JA, Elliot LB, Baggett DA. Occupational dermatitis associated with straw itch mites (*Pyemotes ventricosus*). *JAMA* 1982;247:2821-3.
116. Beacham BE, Kurgansky D. Persistent bite reactions responsive to photochemotherapy. *Br J Dermatol* 1990;123:693-4.
117. Haggard CN. Rat mite dermatitis in children. *Pediatrics* 1955; 15:322-4.
118. Rivers JK, Martin J, Pukay B. Walking dandruff and *Cheyletiella* dermatitis. *J Am Acad Dermatol* 1986;15:1130-3.
119. Cvancara JL, Elston DM. Bullous eruption in a patient with systemic lupus erythematosus: mite dermatitis caused by *Cheyletiella blakei*. *J Am Acad Dermatol* 1997;37:265-7.
120. Bakkers EJM, Fain A. Dermatitis in man and in a dog caused by the mite *Cheyletiella yasguri*. *Br J Dermatol* 1972;87:245-7.
121. Hewitt M, Turk SM. *Cheyletiella* sp. in the personal environment. *Br J Dermatol* 1974;90:679-83.
122. Cohen SR. *Cheyletiella* dermatitis: a mite infestation of rabbit, cat, dog, and man. *Arch Dermatol* 1980;116:435-7.
123. Wagner R, Stallmeister N. *Cheyletiella* dermatitis in humans, dogs and cats. *Br J Dermatol* 2000;143:1110-12.
124. Lee BW. *Cheyletiella* dermatitis. *Arch Dermatol* 1981;117:677-8.
125. Shelley ED, Shelley WB, Pula JF, McDonald SG. The diagnostic challenge of nonburrowing mite bites: *Cheyletiella yasguri*. *JAMA* 1984;251:2690-1.
126. Hewitt M, Walton GS, Waterhouse M. Pet animal infestations and human skin lesions. *Br J Dermatol* 1971;85:215-21.
127. Rasmussen JE. Scabies. *Pediatr Rev* 1994;15:110-14.
128. Elgart M. Scabies. *Dermatol Clin* 1990;8:253-63.
129. Sterling GB, Janniger CK, Kihiczak G, Schwartz RA, Fox MD. Scabies. *Am Fam Phys* 1992;46:1237-41.
130. Chapel TA, Krugel L, Chapel J, Segal A. Scabies presenting as urticaria. *JAMA* 1981;246:1440-1.
131. Parish LC, Millikan LE, Witkowski JA, Schwartzman R. Scabies in the extended care facility. *Int J Dermatol* 1983;22:380-2.
132. Arya V, Molinaro MJ, Majewski SS, Schwartz RA. Pediatric scabies. *Cutis* 2003;71:193-6.
133. Ploysangam T, Breneman DL, Mutasim DF. Cutaneous pseudolymphomas. *J Am Acad Dermatol* 1998;38:877-95.
134. Molinaro MJ, Schwartz RA, Janniger CK. Scabies. *Cutis* 1995;56: 317-21.
135. Thomson J, Cochrane T, Cochran R, McQueen A. Histology simulating reticulosis in persistent nodular scabies. *Br J Dermatol* 1974;90:421-9.
136. Falk ES, Eide TJ. Histologic and clinical findings in human scabies. *Int J Dermatol* 1981;20:600-5.
137. Lyell A. Diagnosis and treatment of scabies. *Br Med J* 1967;2: 223-5.
138. Haag ML, Brozena SJ, Fenske NA. Attack of the scabies: what to do when an outbreak occurs. *Geriatrics* 1993;48:45-6, 51-3.
139. del Giudice P. Ivermectin in scabies. *Curr Opin Infect Dis* 2002; 15:123-6.
140. Carpinelli L. Rilievi statistici e clinici sulla scabbia e la pediculosi. *Chronica Dermatol (Roma)* 1983;14:423-6.
141. Cariello V, Manni M. Sul livornese diacinto cestoni e la scoperta dell'etiologia acarica della scabbia. *Chronica Dermatol (Roma)* 1983;14:433-41.
142. Leppard B, Ashton R, Wieder J. Treatment in dermatology. Oxford: Radcliffe Medical; 1995.
143. Cecchetto MP, Cogo R. Scabbia nodulare: descrizione di due casi clinici. *Chronica Dermatol (Roma)* 1985;16:229-36.
144. Habif TP. Clinical dermatology, a color guide to diagnosis and therapy. St. Louis: Mosby; 1996.
145. Barkwell R, Shields S. Deaths associated with ivermectin treatment of scabies. *Lancet* 1997;349:1144-5.
146. DelGiudice P, Carles M, Couppe P, Bernard E, Lacour JP, Marty P, et al. Successful treatment of crusted (Norwegian) scabies with ivermectin in two patients with human immunodeficiency virus infection. *Br J Dermatol* 1996;135:494-5.
147. Micali G, Lacarrubba F, Lo Guzzo G. Scraping versus videodermatoscopy for the diagnosis of scabies: a comparative study [letter]. *Acta Derm Venereol* 2000;79:396.
148. Lacarrubba F, Musumeci ML, Caltabiano R, Impallomeni R, West DP, Micali G. High-magnification videodermatoscopy: a new noninvasive diagnostic tool for scabies in children. *Pediatr Dermatol* 2001;18:439-41.
149. Micali G, Lacarrubba F. Possible applications of videodermatoscopy beyond pigmented lesions. *Int J Dermatol* 2003;42:430-3.
150. Haustein UF, Hlawka B. Treatment of scabies with permethrin versus lindane and benzyl benzoate. *Acta Derm Venereol* 1989;69:348-51.

151. Elgart MLA. Risk-benefit assessment of agents used in the treatment of scabies. *Drug Safety* 1996;14:386-93.
152. Pruksachatkunakorn C, Damrongsak M, Sinthupuan S. Sulfur for scabies outbreaks in orphanages. *Pediatr Dermatol* 2002;19:448-53.
153. Meinking TL, Taplin D, Hermida JL, Pardo R, Kerdel FA. The treatment of scabies with ivermectin. *N Engl J Med* 1995;333:26-30.
154. Aubin F, Humbert P. Ivermectin for crusted (Norwegian) scabies. *N Engl J Med* 1995;332:612.
155. Dourmishev AL, Dourmishev LA, Schwartz RA. Ivermectin pharmacology and application in dermatology. *Int J Dermatol* In press.
156. Burgess I. *Sarcoptes scabiei* and scabies. *Adv Parasitol* 1994;33:235-92.
157. Arlian LG, Runyan RA, Archar S, Estes SA. Survival and infestivity of *sarcoptes scabiei* var. *canis* and var. *hominis*. *J Am Acad Dermatol* 1984;11:210-5.
158. Burroughs RF, Elston DM. What's eating you? canine scabies. *Cutis* 2003;72:107-9.
159. Spach DH, Liles WC, Campbell GL, Quick RE, Anderson DE Jr, Fritzsche TR. Tick-borne diseases in the United States. *N Engl J Med* 1993;329:936-47.
160. Middleton DB. Tick-borne infections: what starts as a tiny bite may have a serious outcome. *Postgrad Med* 1994;95:131-9.
161. McGinley-Smith DE, Tsao SS. Dermatoses from ticks. *J Am Acad Dermatol* 2003;49:363-92.
162. Parish LC, Witkowski JA, Vassileva S. Superficial parasitic infections. In: *Color atlas of cutaneous infections*. Cambridge: Blackwell Scientific; 1995. p. 149-59.
163. Chesney TM. Bites and infestations. In: Farmer ER, Hood AF, editors. *Pathology of the skin*. Norwalk (CT): Appleton and Lange; 1990. p. 390-4.
164. Yesudian P, Thambiah AS. Persistent papules after tick-bites. *Dermatology (Basel)* 1973;147:214-8.
165. Allen AC. Persistent "insect bites" (dermal eosinophilic granulomas) simulating lymphoblastomas, histiocytoses, and squamous cell carcinomas. *Am J Pathol* 1948;24:367-87.
166. Brown J, Schwartz RA. Wells' syndrome (eosinophilic cellulitis). *Cesko-Slovenska Dermatol* 2002;77:261-3.
167. Schutzer SE, Janniger CK, Schwartz RA. Lyme disease during pregnancy. *Cutis* 1991;47:267-8.
168. Arita T, Ose C, Miyashita A. A case of ixodiasis. *Acta Dermatol (Kyoto)* 1983;78:183.
169. Singh-Behl D, La Rosa SP, Tomecki KJ. Tick-borne infections. *Dermatol Clin* 2003;21:237-44.
170. Brown M, Hebert AA. Insect repellents: an overview. *J Am Acad Dermatol* 1997;36:243-9.
171. Steere AC, Malawista SE, Snyderman DR, Shope RE, Andiman WA, Ross MR, et al. Lyme arthritis: an epidemic of oligoarticular arthritis in children and adults in three Connecticut communities. *Arthritis Rheum* 1977;20:7-17.
172. Burgdorfer W, Barbour AG, Hayes SF, Benach JL, Grunwaldt E, Davis JP. Lyme disease—a tick-borne spirochetosis? *Science* 1982;216:1317-9.
173. Steere AC, Broderick TF, Malawista SE. Erythema chronicum migrans and Lyme arthritis: epidemiologic evidence for a tick vector. *Am J Epidemiol* 1978;108:312-21.
174. Steere AC. Lyme disease. *N Engl J Med* 1989;321:586-96.
175. Burgdorfer W. How the discovery of *Borrelia burgdorferi* came about. *Clin Dermatol* 1993;11:335-8.
176. Anderson JF, Magnarelli LA. Epizootiology of Lyme disease-causing borreliae. *Clin Dermatol* 1993;11:339-51.
177. Stanek G. Epidemiology of Lyme borreliosis. *Acta Derm Venerol (Ljubljana)* 1994;3:13-7.
178. Simeoni J, Conci P, Broger FM. Epidemiology of Lyme borreliosis in Alpe Adria area. *Acta Derm Venerol (Ljubljana)* 1994;3:23-6.
179. Baranton G, Saint Girons I. The agents of Lyme borreliosis. *Acta Derm Venerol (Ljubljana)* 1994;3:27-32.
180. Cinco M. Isolation and antigenic variability of *Borrelia burgdorferi*. *Acta Derm Venerol (Ljubljana)* 1994;3:33-6.
181. Hashimoto Y, Kawagishi N, Sakai H, Takahashi H, Matsuo S, Nakao M, et al. Lyme disease in Japan: analysis of borrelia species using rRNA gene restriction fragment length polymorphism. *Dermatology (Basel)* 1995;191:193-8.
182. Centers for Disease Control. Lyme disease—United States, 2000. *MMWR Morb Mortal Wkly Rep* 2002;50:29-31.
183. Åsbrink E, Hovmark A. Classification, geographic variations, and epidemiology of Lyme borreliosis. *Clin Dermatol* 1993;11:353-7.
184. Trevisan G. Lyme borreliosis; a general survey. *Acta Derm Venerol (Ljubljana)* 1994;3:5-12.
185. Centers for Disease Control. Lyme disease—United States, 1987 and 1988. *MMWR Morb Mortal Wkly Rep* 1989;38:668-72.
186. Oliver JH Jr, Owsley MR, Hutcheson JH, James AM, Chen C, Irby WS, et al. Conspecificity of the ticks *Ixodes scapularis* and *I. dammini* (Acari: Ixodidae). *J Med Entomol* 1993;30:54-63.
187. Wilson ME. Prevention of tick-borne diseases. *Med Clin North Am* 2002;86:219-38.
188. Kuo MM, Lane RS, Giclas PC. A comparative study of mammalian and reptilian alternative pathway of complement-mediated killing of the Lyme disease spirochete (*Borrelia burgdorferi*). *J Parasitol* 2000;86:1223-8.
189. Piesman J, Maupin GO, Campos EG, Happ CM. Duration of adult female *Ixodes dammini* attachment and transmission of *Borrelia burgdorferi*, with description of a needle aspiration isolation method. *J Infect Dis* 1991;163:895-7.
190. Rahn DW, Malawista SE. Lyme disease: recommendations for diagnosis and treatment. *Ann Intern Med* 1991;114:472-81.
191. Abele DC, Anders KH. The many faces and phases of borreliosis I. Lyme disease. *J Am Acad Dermatol* 1990;23:167-85.
192. Berger BW. Erythema migrans. *Clin Dermatol* 1993;11:359-62.
193. Bruckbauer HR, Hofmann H. Skin manifestations in Lyme borreliosis. *Acta Derm Venerol (Ljubljana)* 1994;3:37-48.
194. Sigal LH. Immunopathogenesis of Lyme borreliosis. *Clin Dermatol* 1993;11:415-22.
195. de Koning J. Histopathologic patterns of borrelial lymphocytomas and erythema migrans. *Clin Dermatol* 1993;11:377-83.
196. Zanonati F, Cattonar P, Grandi G. Histochemical and immunohistochemical methods for demonstration of spirochetes in skin biopsies. *Acta Derm Venerol (Ljubljana)* 1994;3:99-104.
197. Stinco G. Lyme disease, atypical skin manifestations. *Acta Derm Venerol (Ljubljana)* 1994;3:49-52.
198. Hovmark A. Role of *Borrelia burgdorferi* in lymphocytomas and sclerotic skin lesions. *Clin Dermatol* 1993;11:363-7.
199. Chodyncka B, Flisiak I, Okrasinska K, Andrzejewska A, Schwartz RA. Lymphocytoma cutis: cases linked with Lyme disease. *Cutis* 2000;66:243-6.
200. Grange F, Wechsler J, Guillaume J, Tortel J, Tortel M, Audhuy B, et al. *Borrelia burgdorferi* associated lymphocytoma cutis simulating a primary cutaneous large B-cell lymphoma. *J Am Acad Dermatol* 2002;47:530-4.
201. DiCaudo DJ, Su WP, Marshall WF, Malawista SE, Barthold S, Persing DH. Acrodermatitis chronica atrophicans in the United States: clinical and histopathologic features of six cases. *Cutis* 1994;54:81-4.
202. Åsbrink E. Acrodermatitis chronica atrophicans. *Clin Dermatol* 1993;11:369-75.
203. Brehmer-Andersson E. Histopathologic patterns of acrodermatitis chronica atrophicans. *Clin Dermatol* 1993;11:385-92.

204. Flisiak I, Schwartz RA, Chodyncka B. Clinical features and specific immunological response against *Borrelia afzelii* in patients with acrodermatitis chronica atrophicans. *J Med* 1999;30:267-78.
205. Moreno C, Kutzner H, Palmedo G, Goerttler E, Carrasco L, Requena L. Interstitial granulomatous dermatitis with histiocytic pseudorosettes: a new histopathologic pattern in cutaneous borreliosis. Detection of *Borrelia burgdorferi* DNA sequences by a highly sensitive PCR-ELISA. *J Am Acad Dermatol* 2003;48:376-84.
206. Bauer J, Leitz G, Palmedo G, Hugel H. Anetoderma: another facet of Lyme disease? *J Am Acad Dermatol* 2003;48(Suppl): S86-S88.
207. Hödl S, Soyer HP. Dermatopathology of Lyme borreliosis. *Acta Derm Venerol (Ljubljana)* 1994;3:89-98.
208. Schutzer SE, Schwartz RA. Diagnosing Lyme disease: often simple, often difficult. *Cutis* 1991;47:229-32.
209. Schutzer SE, Coyle PK, Dunn JJ, Luft BJ, Brunner M. Early and specific antibody response to OspA in Lyme disease. *J Clin Invest* 1994;94:454-7.
210. Schutzer SE, Coyle PK, Belman AL, Golightly MG, Drulle J. Sequestration of antibody to *Borrelia burgdorferi* in immune complexes in seronegative Lyme disease. *Lancet* 1990;1:312-5.
211. Hansen K. Laboratory diagnostic methods in Lyme borreliosis. *Clin Dermatol* 1993;11:407-14.
212. Ruzic-Sabljic E. Detection of *Borrelia burgdorferi* by polymerase chain reaction in the biological fluids. *Acta Derm Venerol (Ljubljana)* 1994;3:105-9.
213. Stanta G, Bonin S, Perin R. Detection of *Borrelia burgdorferi* specific DNA in tissues by PCR technology. *Acta Derm Venerol (Ljubljana)* 1994;3:111-4.
214. Massarotti EM, Luger SW, Rahn DW, Messner RP, Wong JB, Johnson RC, et al. Treatment of early Lyme disease. *Am J Med* 1992; 92:396-403.
215. Shapiro ED, Gerber MA, Holabird NB, Berg AT, Feder HM Jr, Bell GL, et al. A controlled trial of antimicrobial prophylaxis for Lyme disease after deer-tick bites. *N Engl J Med* 1992; 327:1769-73.
216. Stiernstedt G. Therapeutic aspects of Lyme borreliosis. *Clin Dermatol* 1993;11:423-9.
217. Wormser GP, Ramanathan R, Nowakowski J, McKenna D, Holmgren D, Visintainer P, et al. Duration of antibiotic therapy for early Lyme disease. A randomized, double-blind, placebo-controlled trial. *Ann Intern Med* 2003;138:697-704.
218. Kristoferitsch W. Neurologic manifestations in Lyme borreliosis. *Clin Dermatol* 1993;11:393-400.
219. Capello E, Mancardi GL. Neurological complications of Lyme disease. *Acta Derm Venerol (Ljubljana)* 1994;3:59-63.
220. Strle F. Ocular manifestations of Lyme borreliosis. *Acta Derm Venerol (Ljubljana)* 1994;3:71-6.
221. van der Linde MR. Characteristics of Lyme carditis. *Acta Derm Venerol (Ljubljana)* 1994;3:65-70.
222. Monteforte P. Manifestation of Lyme disease in children. *Acta Derm Venerol (Ljubljana)* 1994;3:77-81.
223. Herzer P. Rheumatic manifestations in Lyme borreliosis. *Clin Dermatol* 1993;11:401-6.
224. Lathrop SL, Ball R, Haber P, Mootrey GT, Braun MM, Shadomy SV, et al. Adverse event reports following vaccination for Lyme disease: December 1998-July 2000. *Vaccine* 2002;20:1603-8.
225. GlaxoSmithKline Annual Report 2001. Available at: <http://www.gsk.com/financial/reports/ar2001/annual-report-01/gskrep30.html>. Accessed September 10, 2003.
226. Southcott RV. Some harmful Australian arthropods: scorpions, mites, ticks and myriapods. *Med J Aust* 1986;145:590-5.
227. Baerg WJ. The effect of the venom of some supposedly poisonous arthropods. *Ann Ent Soc Am* 1924;17:343-52.
228. Remington CL. The bite and habits of a giant centipede (*Scolopendra subspinipes*) in the Philippine islands. *Am J Trop Med* 1950;30:453-5.
229. McFee RB, Caraccio TR, Mofenson HC, McGuigan MA. Envenomation by the Vietnamese centipede in a Long Island pet store. *Clin Toxicol* 2002;40:573-4.
230. Bush SP, King BO, Norris RL, Stockwell SA. Centipede envenomation. *Wilderness Environ Med* 2001;12:93-9.
231. Shpall S, Frieden I. Mahogany discoloration of the skin due to the defensive secretion of a millipede. *Pediatr Dermatol* 1991; 8:25-7.
232. Radford AJ. Millipede burn in man. *Trop Geogr Med* 1975;27: 279-87.
233. Mason GH, Thomson HD, Fergin P, Anderson R. Spot diagnosis: the burning millipede. *Med J Aust* 1994;160:726.
234. Elston DM. What's eating you? millipedes. *Cutis* 2001;67:452.
235. Hudson BJ, Parsons GA. Giant millipede 'burns' and the eye. *Trans Roy Soc Trop Med Hyg* 1997;91:183-5.
236. Mumcuoglu KY, Miller J, Gofin R, Adler B, Ben-Ishai F, Almog R, et al. Epidemiological studies on head lice infestation in Israel: parasitological examination in children. *Int J Dermatol* 1990; 29:502-6.
237. Meinking TL, Taplin D, Kalter DC, Eberle MW. Comparative efficacy of treatments for pediculosis capitis infestations. *Arch Dermatol* 1986;122:267-71.
238. Rochese F. Generalized dermatitis from *Pediculosis capitis*. *N Engl J Med* 1946;234:665-9.
239. Taplin K, Meinking TL, Castillero PM, Sanchez R. Permethrin 1% cream for the treatment of *Pediculus humanus var capitis* infestation. *Pediatr Dermatol* 1986;3:344-8.
240. Meinking TL, Taplin D. Advances in pediculosis, scabies, and other mite infestations. *Adv Dermatol* 1990;5:131-51.
241. Rafanelli A. *Impiego del malathion gel per uso locale nel trattamento della pediculosi*. *Chronica Dermatol (Roma)* 1983;14:413-22.
242. Sapiro JD. The art and science of bedside diagnosis. Baltimore: Williams and Wilkins; 1990.
243. Gratz NG. Human lice: their prevalence, control, and resistance to insecticides. Geneva: World Health Organization; 1997.
244. Speare R, Cahill C, Thomas G. Head lice on pillows, and strategies to make a small risk even less. *Int J Dermatol* 2003;42: 626-9.
245. Elston DM. Controversies concerning the treatment of lice and scabies. *J Am Acad Dermatol* 2002;46:794-6.
246. Yoon KS, Gao JR, Lee SH, Clark JM, Brown L, Taplin D. Permethrin-resistant human head lice, *Pediculus capitis*, and their treatment. *Arch Dermatol* 2003;139:994-1000.
247. Elston DM. What's eating you? *Pediculus humanus* (head louse and body louse). *Cutis* 1999;63:259-64.
248. Fournier PE, Ndiokubwayo JB, Guidran J, Kelly PJ, Raoult D. Human pathogens in body and head lice. *Emerg Infect Dis* 2002;8:1515-8.
249. Workowski KA. Sexually transmitted diseases treatment guidelines 2002. *MMWR Morb Mortal Wkly Rep* 2002;57:1.
250. Elston DM. What's eating you? psocoptera (book lice, psocids). *Cutis* 1999;64:307-8.
251. Stokes DW. A guide to observing insect lives. Boston: Little, Brown; 1983. p. 12.
252. Sattenspiel L. Tropical environments, human activities, and the transmission of infectious diseases. *Am J Phys Anthropol* 2000; Suppl 31:3-31.
253. Samady JA, Janniger CK, Schwartz RA. Cutaneous and mucocutaneous leishmaniasis. *Cutis* 1996;57:13-20.
254. Reunala T, Brummer-Korvenkontio H, Karppinen A, Coulie P, Palosuo T. Treatment of mosquito bites with cetirizine. *Clin Exp Allergy* 1993;23:72-5.

255. Smith KJ, Skelton HG, Vogel P, Yeager J, Baxter D, Wagner KF. Exaggerated insect bite reactions in patients positive for HIV. *J Am Acad Dermatol* 1993;29:269-72.
256. Frazier CA. Biting insects. *Arch Dermatol* 1973;107:400-2.
257. Tokura Y. Lymphocyte populations associated with exaggerated insect bite reaction. *J Am Acad Dermatol* 1994;31:298-9.
258. Karppinen A, Kautiainen H, Petman L, Burri P, Reunala T. Comparison of cetirizine, ebastine, and loratadine in the treatment of immediate mosquito-bite allergy. *Allergy* 2002;57:534-7.
259. Nash D, Mostashari F, Fine A, Miller J, O'Leary D, Murray K, et al. The outbreak of West Nile virus infection in the New York City area in 1999. *N Engl J Med* 2001;344:1807-14.
260. Petersen LR, Marfin AA, Gubler DJ. West Nile virus. *JAMA* 2003;290:524-8.
261. Campbell GL, Marfin AA, Lanciotti RS, Gubler DJ. West Nile virus. *Lancet Infect Dis* 2002;2:519-29.
262. Petersen LR, Marfin AA. West Nile virus: a primer for the clinician. *Ann Intern Med* 2002;137:173-9.
263. Centers for Disease Control. Provisional surveillance summary of the West Nile virus epidemic—United States, January–November 2002. *MMWR Morb Mortal Wkly Rep* 2002;51:1129-33.
264. Mostashari F, Bunning ML, Kitsutani PT, Singer DA, Nash D, Cooper MJ, et al. Epidemic West Nile encephalitis, New York, 1999: results of a household-based seroepidemiological survey. *Lancet* 2001;358:261-4.
265. Centers for Disease Control. Outbreak of West Nile-like viral encephalitis—New York, 1999. *MMWR Morb Mortal Wkly Rep* 1999;48:845-59.
266. Harford-Cross M. Tendency to being bitten by insects among patients with eczema and with other dermatoses. *Br J Gen Pract* 1993;43:339-40.
267. Steffen C. Clinical and histopathologic correlation of midge bites. *Arch Dermatol* 1981;117:785-7.
268. Okulicz JF, Elston DM, Schwartz RA. Cutaneous onchocerciasis (African river blindness). *eMedicine Dermatol* [serial online] 2002;3(9). Available at: <http://author.emedicine.com/derm/topic637.htm>. Accessed: Aug 20, 2003.
269. Kpea N, Zywockinski C. Flies in the flesh: a case report and review of cutaneous myiasis. *Cutis* 1995;55:47-8.
270. Mian EU, Agostini G, Gianfaldoni R. Gangrena fulminante dei genitali con miasi da sarcophaga carnaria. *Chronica Dermatol (Roma)* 1983;14:461-6.
271. Guillozet N. Diagnosing myiasis. *JAMA* 1980;244:698-9.
272. Swetter SM, Stewart MI, Smoller BR. Cutaneous myiasis following travel to Belize. *Int J Dermatol* 1996;35:118-20.
273. Tsuda S, Nagaji J, Kurose K, Miyasato M, Sasai Y, Yoneda Y. Furuncular cutaneous myiasis caused by *Dermatobia hominis* larvae following travel to Brazil. *Int J Dermatol* 1996;35:121-3.
274. Radentz WH. Leishmaniasis: clinical manifestations, immunologic responses, and treatment. *J Assoc Milit Dermatol* 1987;7:15-21.
275. Evans TG. Leishmaniasis. *Infect Dis Clin North Am* 1993;7:527-46.
276. Kim YA, Schwartz RA. The influence of migration and travel. United States of America. In: Millikan LE, Parish LC, editors. *Global dermatology. Diagnosis and management according to geography, climate and culture*. Berlin: Springer-Verlag; 1994. p. 45-50.
277. Ross AJ, Schneider JS, Schwartz RA. An unusual granuloma in an American returning from India clinically resembling leishmaniasis. *Ariz Med* 1982;39:376-7.
278. Janniger CK, Schutzer SE, Schwartz RA. Childhood insect bite reactions to ants, wasps, and bees. *Cutis* 1994;54:14-6.
279. Hur W, Ahn SK, Lee SH, Kang WH. Cutaneous reaction induced by retained bee stinger. *J Dermatol* 1991;18:736-9.
280. Parker JL, Santrach PJ, Dahlberg MJE, Yunginger JW. Evaluation of Hymenoptera-sting sensitivity with deliberate sting challenges: inadequacy of present diagnostic methods. *J Allergy Clin Immunol* 1982;69:200-7.
281. Chafee FH. The prevalence of bee sting allergy in an allergic population. *Acta Allergol* 1970;25:292-3.
282. Valentine MD, Schuberth KC, Kagey-Sobotka A, Graft DF, Kwitrovich KA, Szklo M, et al. The value of immunotherapy with venom in children with allergy to insect stings. *N Engl J Med* 1991;323:1601-3.
283. Settiple GA, Boyd GK. Prevalence of bee sting allergy in 4,992 boy scouts. *Acta Allergol* 1970;25:286-91.
284. Golden DBK. Epidemiology of allergy to insect venoms and stings. *Allergy Proc* 1989;10:103-7.
285. Barnard JH. Studies of 400 Hymenoptera sting deaths in the United States. *J Allergy Clin Immunol* 1973;52:259-64.
286. Mauriello PM, Barde SH, Georgitis JW, Reisman RE. Natural history of large local reactions from stinging insects. *J Allergy Clin Immunol* 1984;74:494-8.
287. Brown H, Bernton HS. Allergy to the Hymenoptera: clinical study of 400 patients. *Arch Intern Med* 1970;125:665-9.
288. Frazier CA. Allergic reactions to insect stings: a review of 180 cases. *South Med J* 1964;57:1023-34.
289. Mosbech H. Clinical toxicology of hymenoptera stings. In: Meier J, White J, editors. *Handbook of clinical toxicology of animal venoms and poisons*. New York: CRC; 1995. p. 349-59.
290. Lockey RF, Turkeltaub PC, Baird-Warren IA, Olive CA, Olive ES, Peppe BC, et al. The hymenoptera venom study I, 1979-1982: demographics and history-sting data. *J Allergy Clin Immunol* 1988;82:370-81.
291. Reisman RE. Natural history of insect sting allergy: relationship of severity of symptoms of initial sting anaphylaxis to re-sting reactions. *J Allergy Clin Immunol* 1992;90:335-9.
292. Bousquet J, Knani J, Velasquez G, Menardo JL, Gilloux L, Michel FB. Evolution of sensitivity of hymenoptera venom in 200 allergic patients followed for up to 3 years. *J Allergy Clin Immunol* 1989;84:944-50.
293. Bernstein DI, Mittman RJ, Kagen SL, Korbek L, Enrione M, Bernstein IL. Clinical and immunologic studies in hymenoptera-sensitive patients. *J Clin Allergy Immunol* 1989;84:951-9.
294. van der Linden PW, Struyvenberg A, Kraaijenhagen RJ, Hack CE, van der Zwan JK. Anaphylactic shock after insect-sting challenge in 138 persons with a previous insect-sting reaction. *Ann Intern Med* 1993;118:161-8.
295. Charpin D, Birnbaum J, Lanteaume A, Vervloet D. Prevalence of allergy to hymenoptera stings in different samples of the general population. *J Allergy Clin Immunol* 1992;90:331-4.
296. Case RL, Altman LC, VanArsdel PP Jr. Role of cell-mediated immunity in hymenoptera allergy. *J Allergy Clin Immunol* 1981;68:399-405.
297. Lahourcae M. Quelques precisions sur la morphologie et la biologie de *scleroderma domestica* latr. petit hymenoptere bethylide vunerant. *Ann Parasitol* 1962;37:848-60.
298. Reisman RE. Insect stings. *N Engl J Med* 1994;331:523-7.
299. Hermes B, Haas N, Grabbe J, Czarnetzki BM. Foreign-body granuloma and IgE-pseudolymphoma after multiple bee stings. *Br J Dermatol* 1994;130:780-4.
300. Hardwick WE, Royall JA, Pettitt BA, Tilden SJ. Near fatal fire ant envenomation of a newborn. *Pediatrics* 1992;90:622-4.
301. Kundrotas L. Images in clinical medicine: sting of the fire ant (*Solenopsis*). *N Engl J Med* 1993;329:1317.
302. Schuman SH, Caldwell ST. 1990 South Carolina physician survey of tick, spider and fire ant morbidity. *JSC Med Assoc* 1991;87:429-32.
303. Clemmer DI, Serfling RE. The imported fire ant: dimensions of the urban problem. *South Med J* 1975;68:1113-8.

304. Pinnas JL, Strunk RC, Wang TM, Thompson HC. Harvester ant sensitivity: in vitro and in vivo studies using whole body extracts and venom. *J Allergy Clin Immunol* 1977;59:10-16.
305. Lofgren CS. The economic importance and control of the imported fire ant in the United States. In: Vinson BS, editor. The economic impact and control of social insects. New York: Praeger; 1986. p. 227-56.
306. deShazo RD, Griffing C, Kwan TH, Banks WA, Dvorak HF. Dermal hypersensitivity reactions to imported fire ants. *J Allergy Clin Immunol* 1984;74:841-7.
307. Lofgren CS, Banks WA, Glancey BM. Biology and control of imported fire ants. *Ann Rev Entomol* 1975;20:1-30.
308. Rhoades RB, Schafer WL, Newman M, Lockey R, Dozier RM, Wubben PF, et al. Hypersensitivity to the imported fire ant in Florida: report of 104 cases. *J Fla Med Assoc* 1977;64:247-54.
309. Rhoades RB, Stafford CT, James FK Jr. Survey of fatal anaphylactic reactions to imported fire ant stings: report of the Fire Ant Subcommittee of the American Academy of Allergy and Immunology. *J Allergy Clin Immunol* 1989;84:159-62.
310. Stafford CT, Hoffman DR, Rhoades RB. Allergy to imported fire ants. *South Med J* 1989;82:1520-7.
311. Stafford CT, Hutto LS, Rhoades RB, Thompson WO, Impson LK. Imported fire ant as a health hazard. *South Med J* 1989;82:1515-9.
312. Adams CT, Lofgren CS. Red imported fire ants (hymenoptera: formicidae): frequency of sting attacks on residents of Sumter County, Georgia. *J Med Entomol* 1981;18:378-82.
313. Caro MR, Derbes VJ, Jung R. Skin responses to the sting of the imported fire ant (*Solenopsis saevissima*). *Arch Dermatol* 1957;75:475-88.
314. Triplett RF. The imported fire ant: health hazard or nuisance? *South Med J* 1976;69:258-9.
315. Bloom FL, DelMastro PR. Imported fire ant death: a documented case report. *J Fla Med Assoc* 1984;71:87-90.
316. deShazo RD, Banks WA. Medical consequences of multiple fire ant stings occurring indoors. *J Allergy Clin Immunol* 1994;93:847-50.
317. Dib G, Ferguson RK, Sljivic V. Hypersensitivity to samsum ant. *Lancet* 1992;339:552-3.
318. Kemp SF, deShazo RD, Moffitt JE, Williams DF, Buhner WA. Expanding habitat of the imported fire ant (*Solenopsis invicta*): a public health concern. *J Allergy Clin Immunol* 2000;105:683-91.
319. Hunt GR. Bites and stings of uncommon arthropods: reduviids, fire ants, puss caterpillars, and scorpions. *Postgrad Med* 1981;70:107-14.
320. Parrino J, Kandawalla NM, Lockey RF. Treatment of local skin response to imported fire ant sting. *South Med J* 1981;74:1361-4.
321. deShazo RD, Butcher BT, Banks WA. Reactions to the stings of the imported fire ant. *N Engl J Med* 1990;323:462-6.
322. deShazo RD, Williams DF, Moak ES. Fire ant attack on residents in health care facilities: a report of two cases. *Ann Int Med* 1999;131:424-9.
323. Caplan EL, Ford JL, Young PF, Ownby DR. Fire ants represent an important risk for anaphylaxis among residents of an endemic region. *J Allergy Clin Immunol* 2003;111:1274-7.
324. Tankersley MS, Walker RL, Butler WK, Hagan LL, Napoli DC, Freeman TM. Safety and efficacy of an imported fire ant rush immunotherapy protocol with and without prophylactic treatment. *J Allergy Clin Immunol* 2002;109:556-62.
325. Bartley JD. Bed bug infestation: its control and management. *Military Med* 139:884-6.
326. Mayans MV, Hall AJ, Inskip HM, Lindsay SW, Chotard J, Mendy M, et al. Do bedbugs transmit hepatitis B? *Lancet* 1994;343:761-3.
327. Crissey JT. Bedbugs: an old problem with a new dimension. *Int J Dermatol* 1981;20:411-4.
328. Elston DM, Stockwell S. What's eating you? bedbugs. *Cutis* 2000;65:262-4.
329. Thomas I, Kihiczak GG, Schwartz RA. Bedbug bites: a review. *Int J Dermatol* In press.
330. Schwartz RA, Petkó P, Gorkiewicz-Petkó A. Bedbug bites. *eMedicine Dermatol* [serial online] 2004;5(3). Available at: <http://author.emedicine.com/derm/topic600.htm>.
331. El-Mofty MM, Sakr SA, Younis MWF. Induction of skin papillomas in the rabbit, *Oryctolagus cuniculus*, by bites of a blood-sucking insect, *Cimex lectularius*, irradiated by gamma rays. *J Invest Dermatol* 1989;93:630-2.
332. Editorial: bed bugs, insects, and hepatitis B. *Br Med J* 1979;2:752.
333. Plorde JJ. Flagellates. In: Sherris JC, editor. Medical microbiology. An introduction to infectious diseases. Norwalk (CT): Appleton and Lange;1990. p. 729-48.
334. Edwards L, Lynch PJ. Anaphylactic reaction to kissing bug bites. *Ariz Med* 1984;41:159-61.
335. Moran ME, Ehreth JT, Drach GW. Venomous bites to the external genitalia: an unusual cause of acute scrotum. *J Urol* 1992;147:1085-6.
336. Costa CHN, Costa MT, Weber JN, Gilks GF, Castro C, Marsden PD. Skin reactions to bug bites as a result of xenodiagnosis. *Trans Royal Soc Trop Med Hyg* 1981;75:405-8.
337. Lynch PJ, Pinnas JL. Kissing bug bites: *Triatoma* species as an important cause of insect bites in the southwest. *Cutis* 1978;22:585-91.
338. Shields TL, Walsh EN. Kissing bug bite. *Arch Dermatol* 1956;74:14.
339. Marshall NA, Street DH. Allergy to triatoma protracta (Heteroptera: Reduviidae): etiology, antigen preparation, diagnosis, and immunotherapy. *J Med Entomol* 1982;19:248-52.
340. Prata A. Clinical and epidemiological aspects of Chagas disease. *Lancet Infect Dis* 2001;1:92-100.
341. Centers for Disease Control. Pneumonic plague—Arizona, 1992. *JAMA* 1992;268:2146-7.
342. Centers for Disease Control. Plague—United States, 1992. *JAMA* 1992;268:3055.
343. Centers for Disease Control. Human plague—United States, 1993-1994. *JAMA* 1994;271:1312.
344. Vennos E, Burke E, Johns C, Miller S. Tungiasis. *Cutis* 1995;56:206-7.
345. Elston DM. What's eating you? *Ctenocephalides* fleas (dog and cat fleas). *Cutis* 1998;62:15.
346. Rosen T. Caterpillar dermatitis. *Dermatol Clin* 1990;8:245-52.
347. Shama SK, Etkind PH, Odell TM, Canada AT, Finn AM, Soter NA. Gypsy-moth-caterpillar dermatitis. *N Engl J Med* 1982;306:1300-1.
348. Burnett JW, Calton GJ, Morgan RJ. Caterpillar and moth dermatitis. *Cutis* 1986;37:320.
349. Beaucher WN, Farnham JE. Gypsy-moth-caterpillar dermatitis. *N Engl J Med* 1982;306:1301-2.
350. Allen VT, Miller OF III, Tyler WB. Gypsy moth caterpillar dermatitis—revisited. *J Am Acad Dermatol* 1991;24:979-81.
351. Stipetic ME, Rosen PB, Borys DJ. A retrospective analysis of 96 "asp" (*Megalopyge opercularis*) envenomations in central Texas during 1996. *Clin Toxicol* 1999;37:457-62.
352. Severs GA, Elston DM. What's eating you? *Megalopyge opercularis*. *Cutis* 2003;71:445-8.
353. Gardner TL, Elston DM. Painful papulovesicles produced by the puss caterpillar. *Cutis* 1997;60:125-6.
354. Nicholls DSH, Christmas TI, Greig DE. Oedemerid blister beetle dermatosis: a review. *J Am Acad Dermatol* 1990;22:815-9.

355. Lehmann CF, Pipkin JL, Ressmann AC. Blister beetle dermatosis. *Arch Dermatol* 1955;71:36-8.
356. Chalmers AJ, King HH. Blister beetles as a public nuisance. *New Orleans Med Surg J* 1917;70:445-55.
357. Swarts WB, Wanamaker JF. Skin blisters caused by vesicant beetles. *JAMA* 1946;131:594-5.
358. Fleisher TL, Fox I. Oedemerid beetle dermatosis. *Arch Dermatol* 1970;101:601-5.
359. Christmas TI, Nicholls D, Holloway BA, Greig D. Blister beetle dermatosis in New Zealand. *N Z Med J* 1987;100:515-7.
360. Millard PT. Whiplash dermatitis produced by the common rove beetle. *Med J Aust* 1954;1:741-4.
361. Brazzelli V, Martinoli S, Prestinari F, Rosso R, Borroni G. Staphylinid blister beetle dermatitis. *Contact Dermatitis* 2002;46:183-4.
362. Okumura GT. A report of cantharidiasis and allergy caused by *Trogoderma* (Coleoptera: Dermestidae). *Calif Vector Views* 1967;14:19-22.
363. Browne SG. Cantharidin poisoning due to a "blister beetle." *Br Med J* 1960;2:1290-1.
364. Bertaux B, Prost C, Heslan M, Dubertret L. Cantharide acantholysis: endogenous protease activation leading to desmosomal plaque dissolution. *Br J Dermatol* 1988;118:157-65.
365. Cormia FE, Lewis GM. Contact dermatitis from beetles, with a report of a case due to the carpet beetle (*Anthrenus scrophulariae*). *NY State J Med* 1948;48:2037-9.

Answers to CME examination

Identification No. 804-106

June 2004 issue of the Journal of the American Academy of Dermatology

Questions 1-30, Steen CJ, Carbonaro PA, Schwartz RA. *J Am Acad Dermatol* 2004;50:819-42.

- | | |
|-------|-------|
| 1. e | 16. c |
| 2. d | 17. d |
| 3. e | 18. a |
| 4. d | 19. b |
| 5. d | 20. e |
| 6. a | 21. b |
| 7. c | 22. c |
| 8. c | 23. b |
| 9. d | 24. d |
| 10. e | 25. d |
| 11. d | 26. e |
| 12. a | 27. b |
| 13. e | 28. d |
| 14. a | 29. b |
| 15. d | 30. b |